

CASES

Case example 1

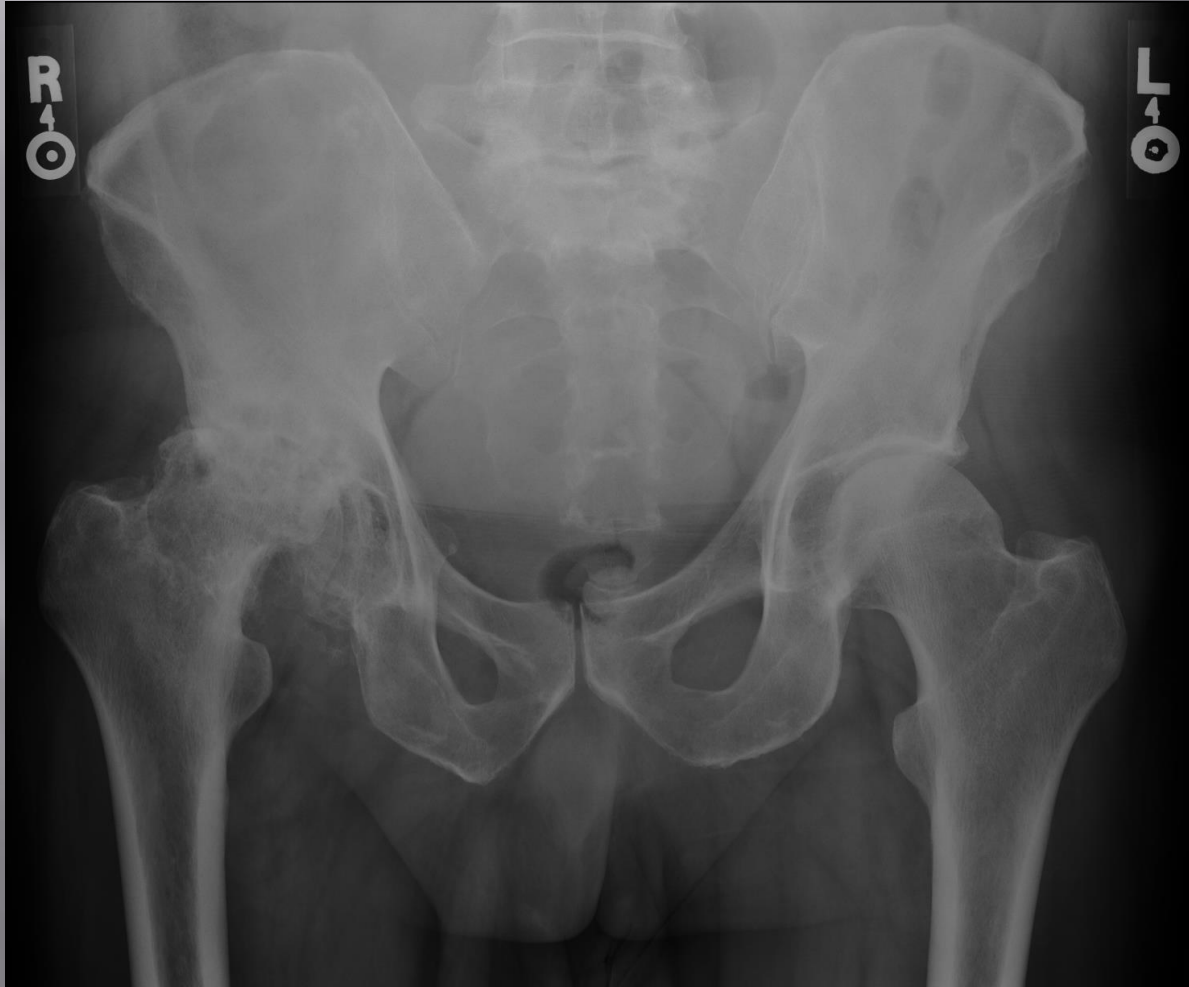

Immediate post-op

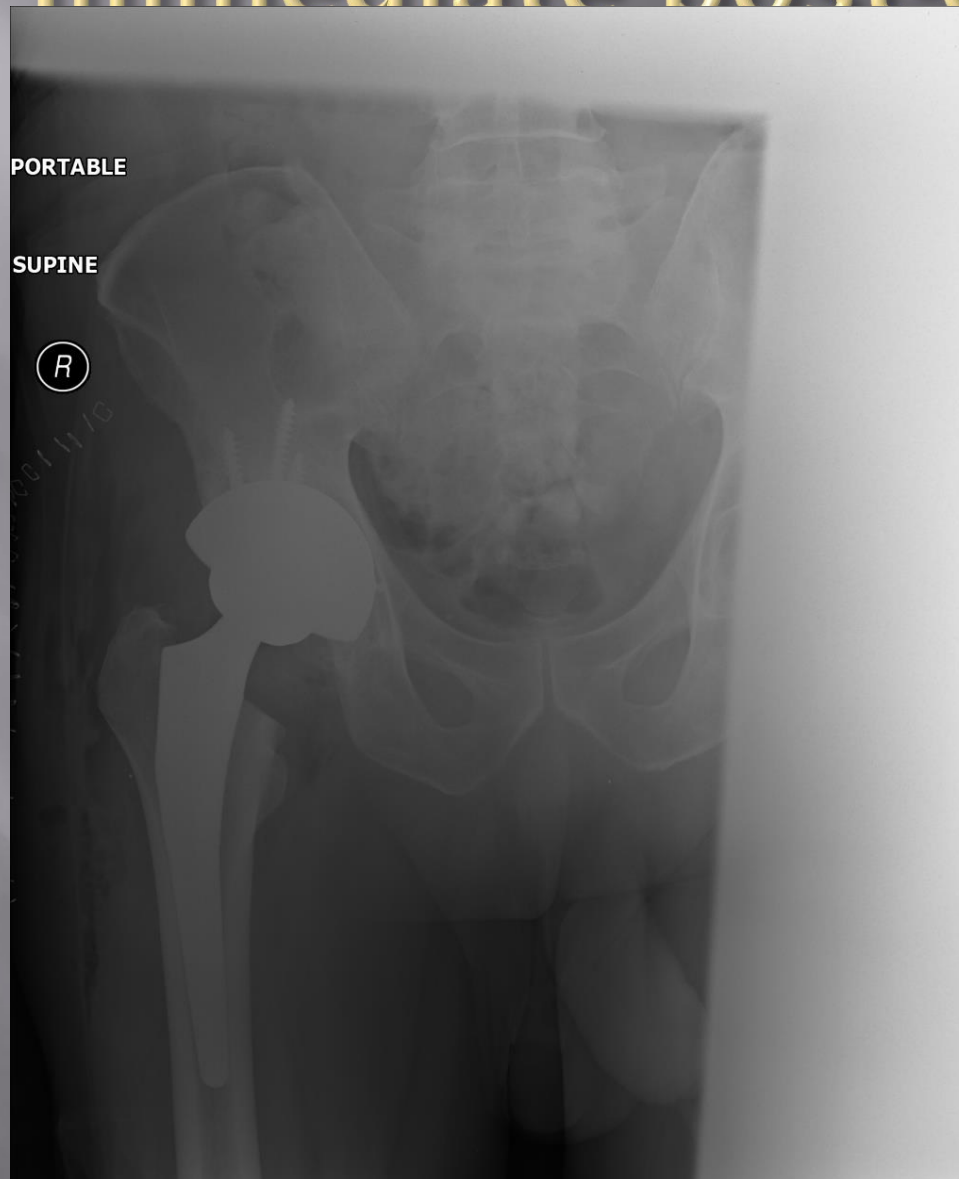

Case 2-Boles





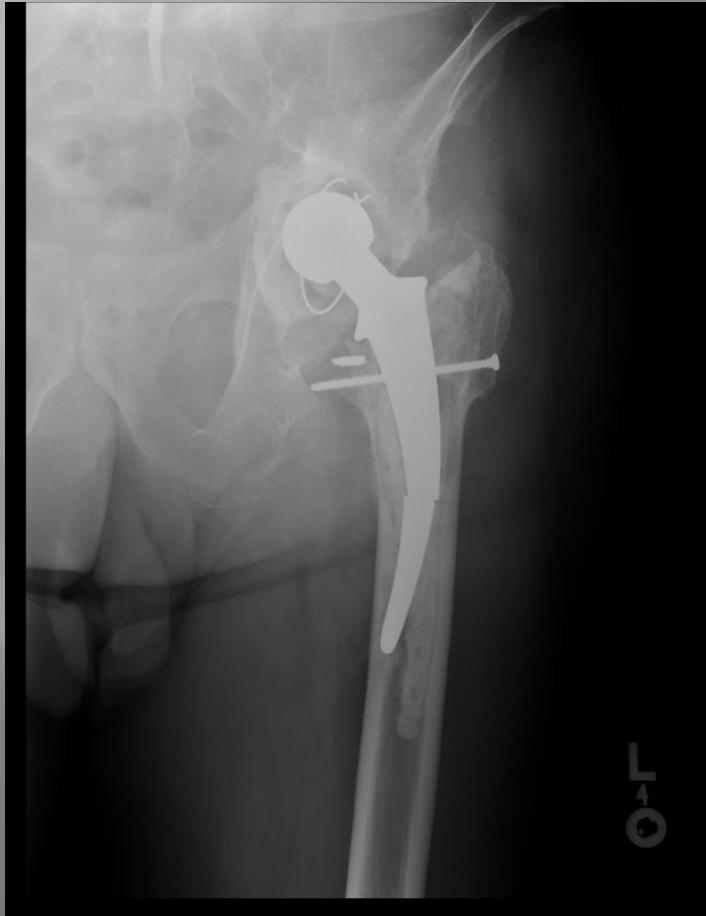

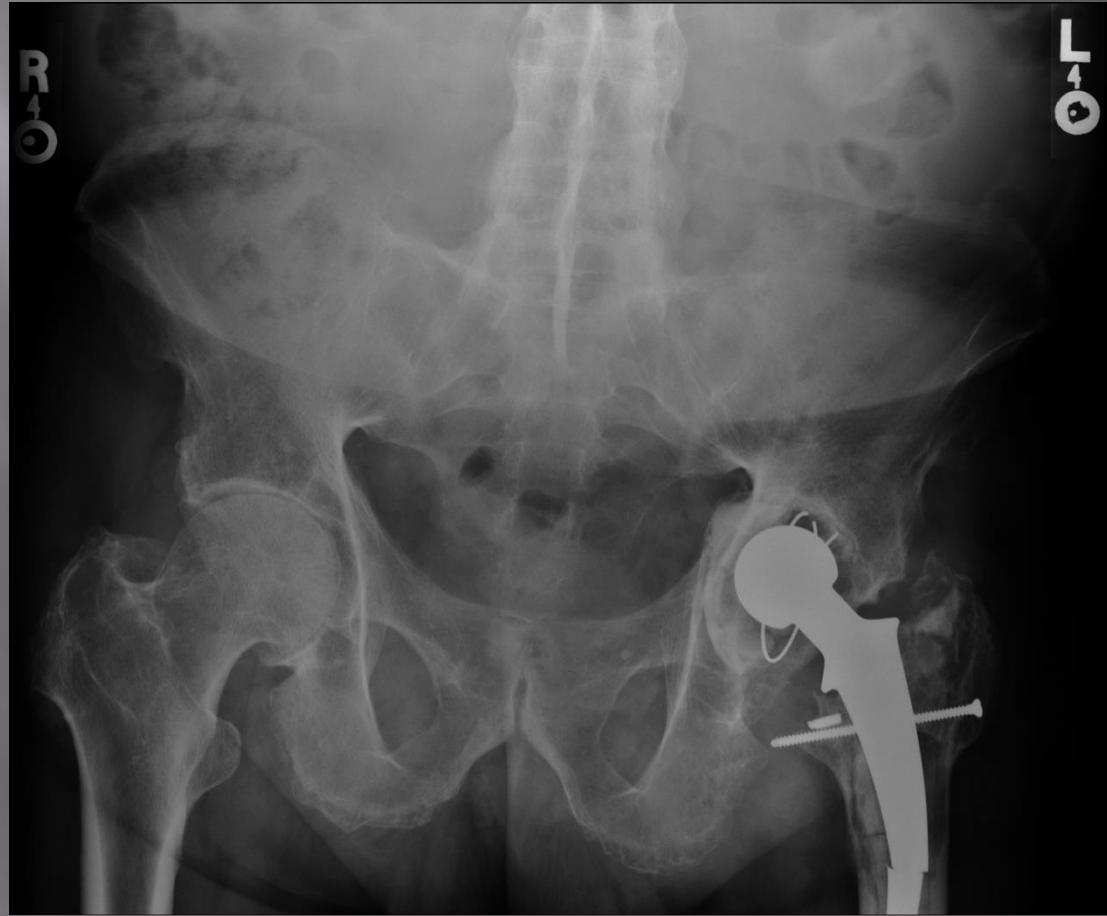

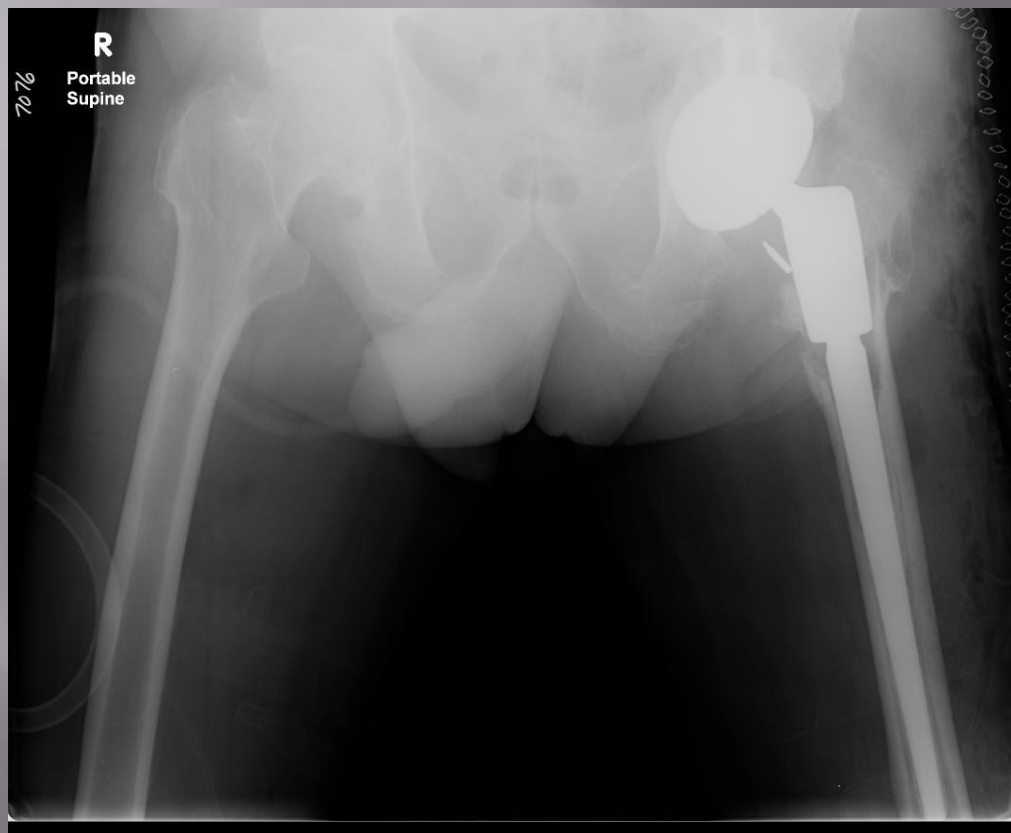

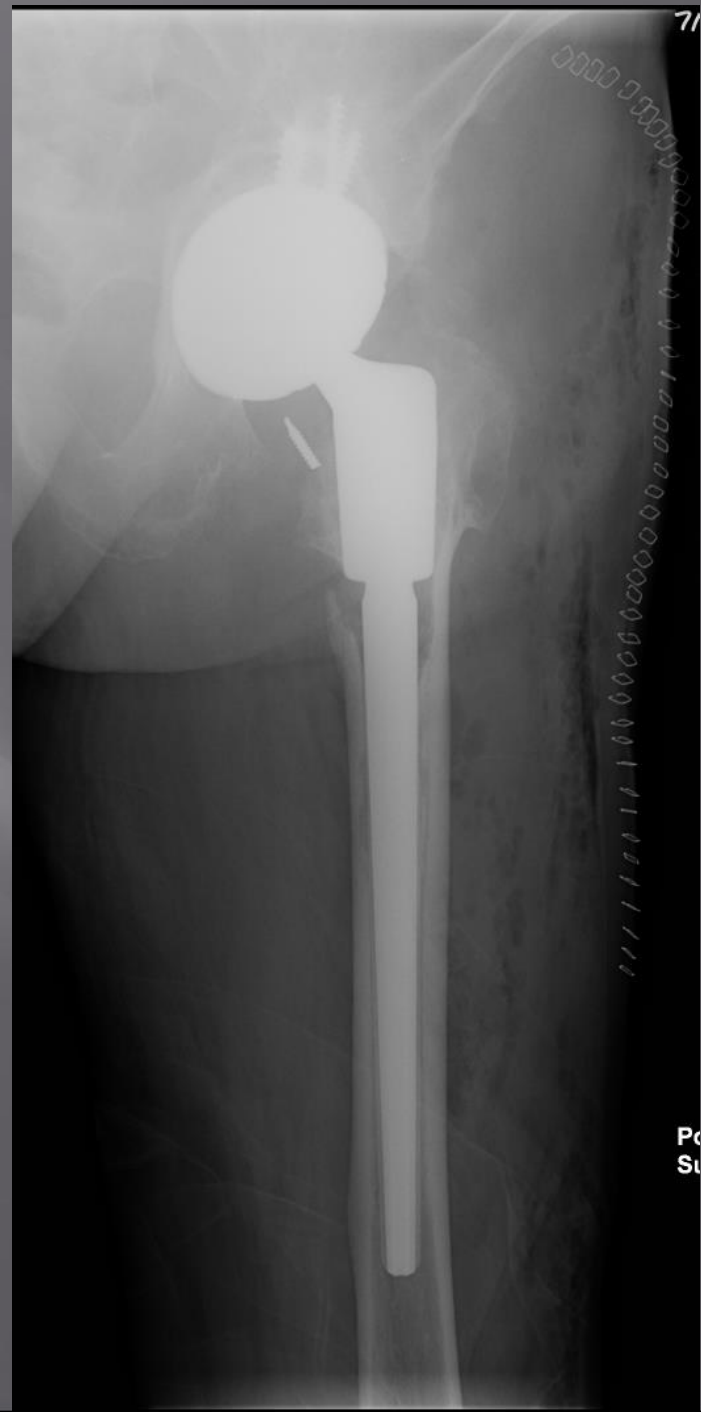

Case 3- Knee instability



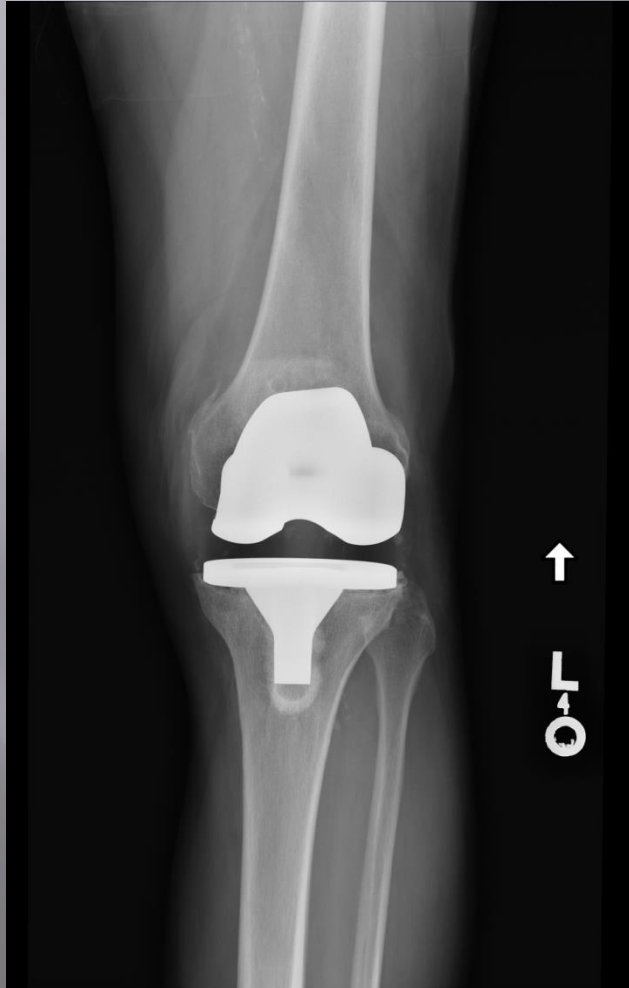

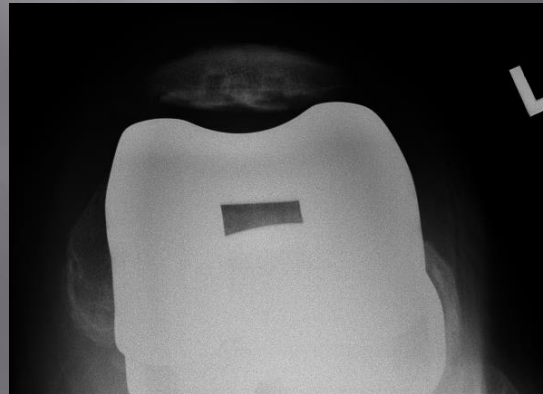

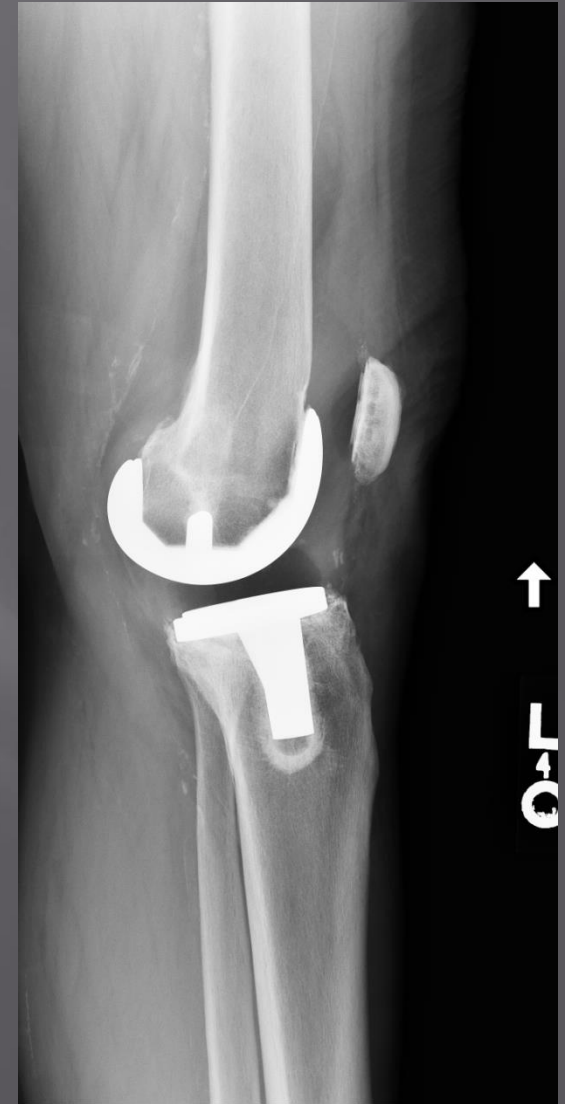

Case 3-post-op



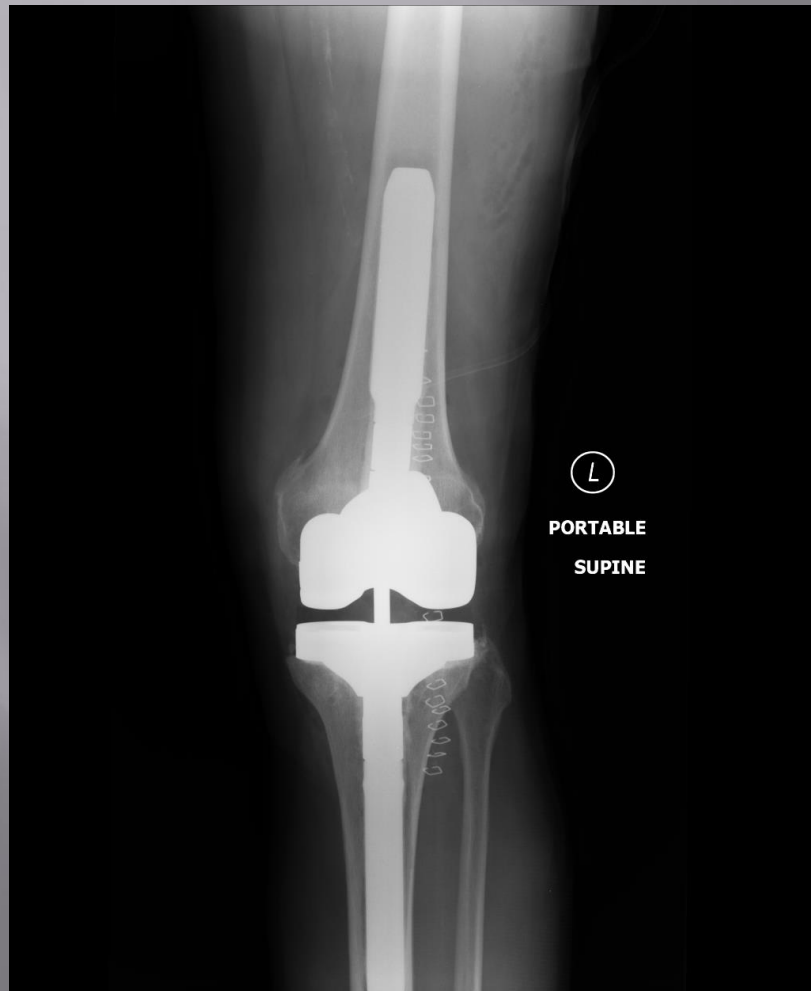

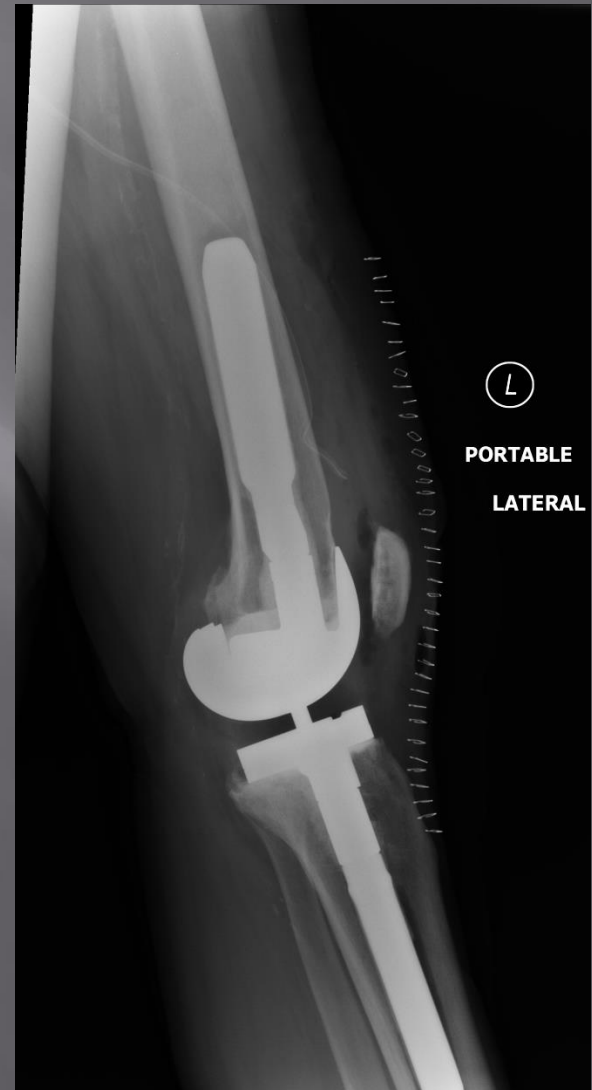

Case 4- Stem Subsidence

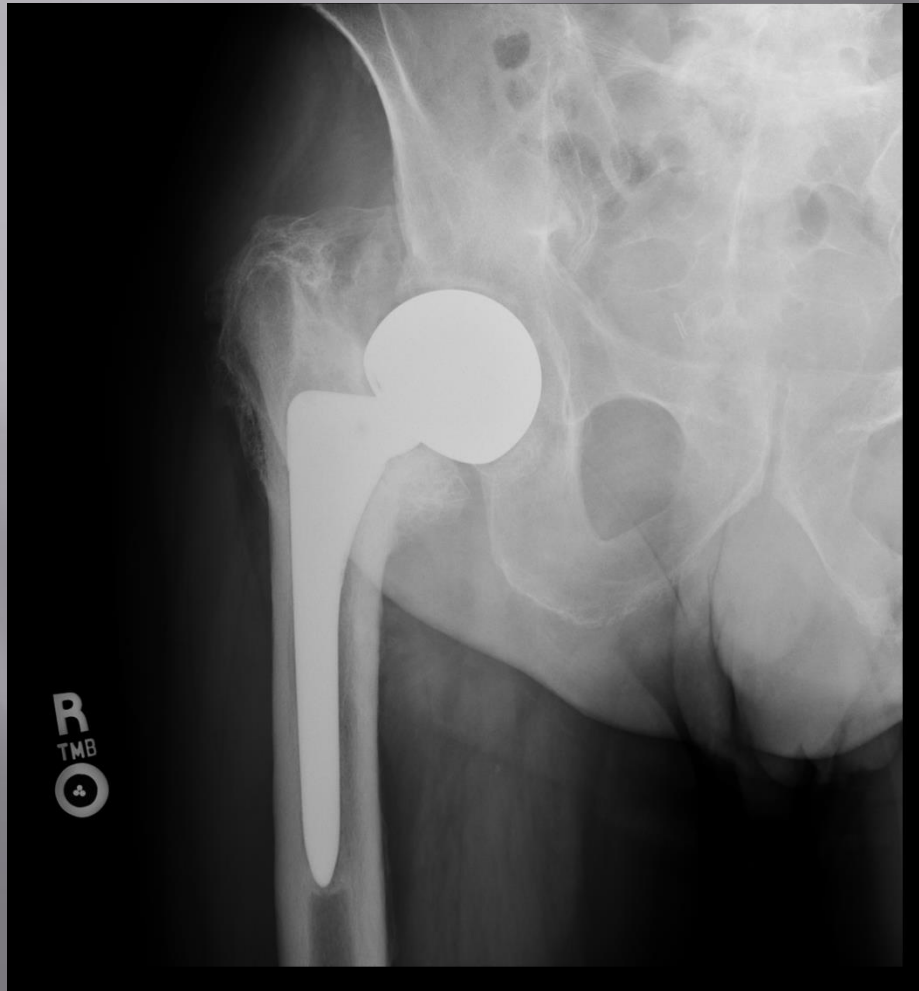

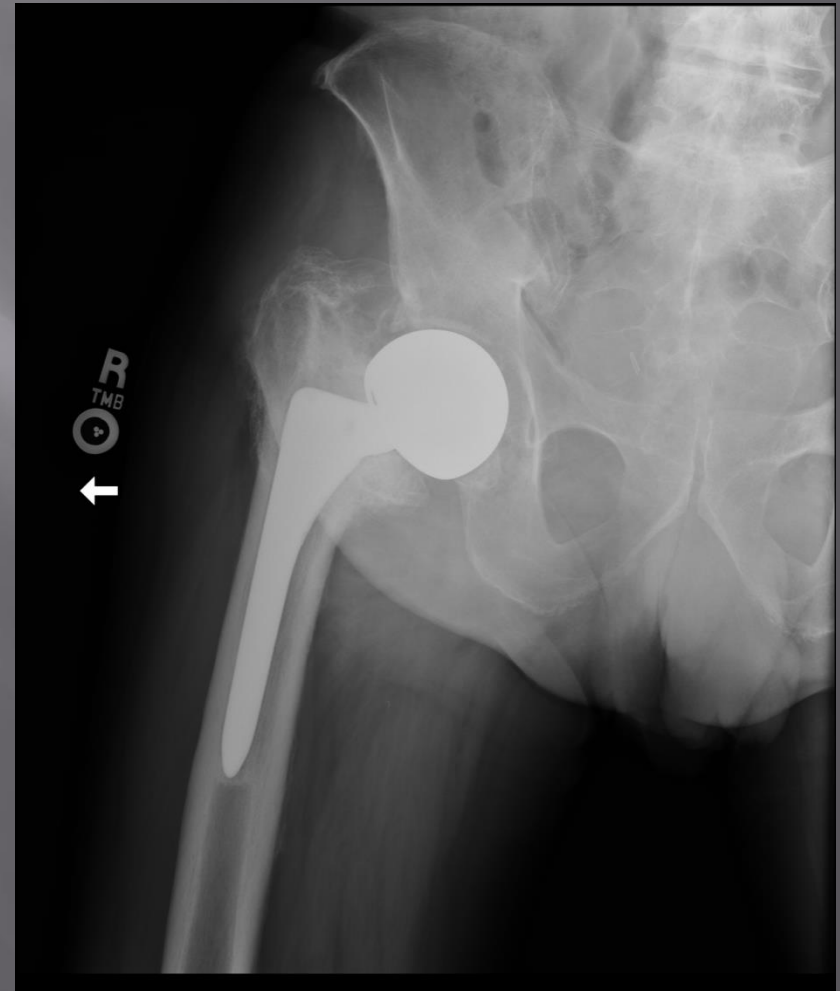

Case 4- Carter





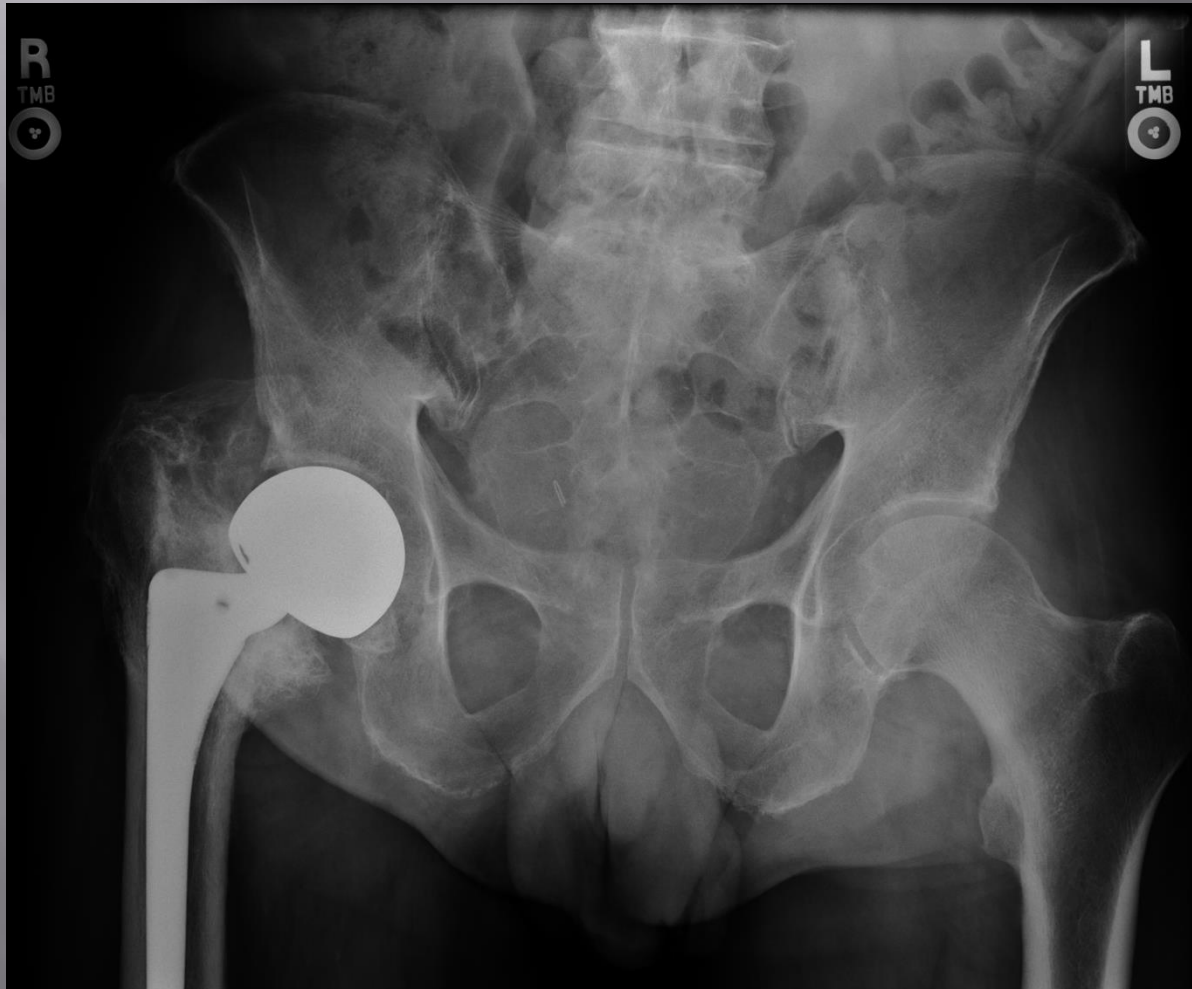

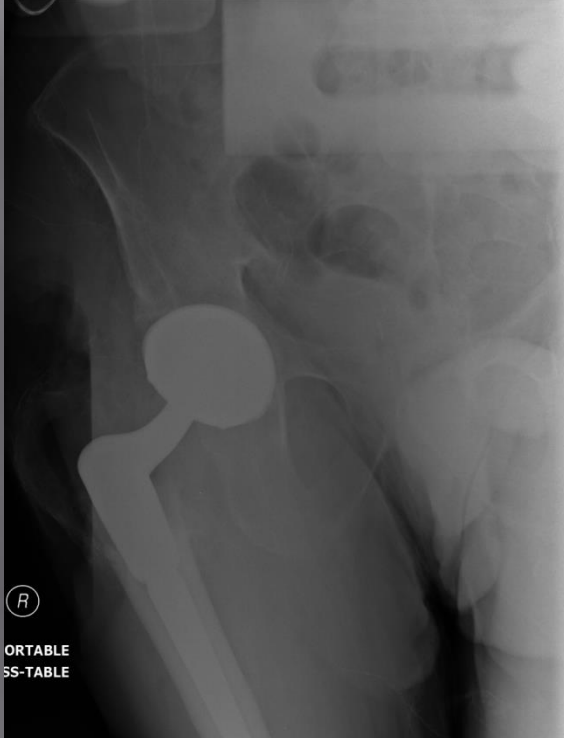

Case 5



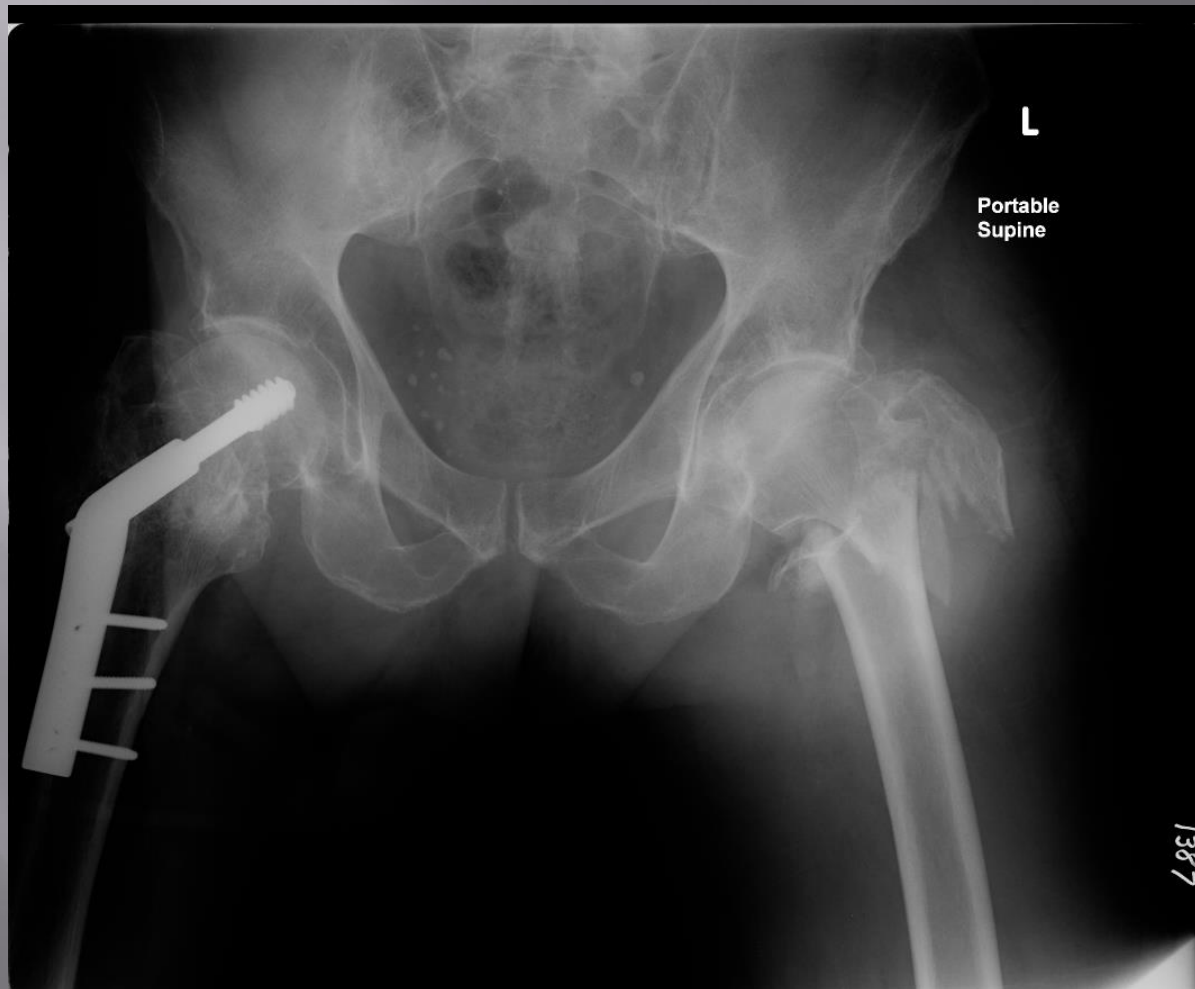

Case 5



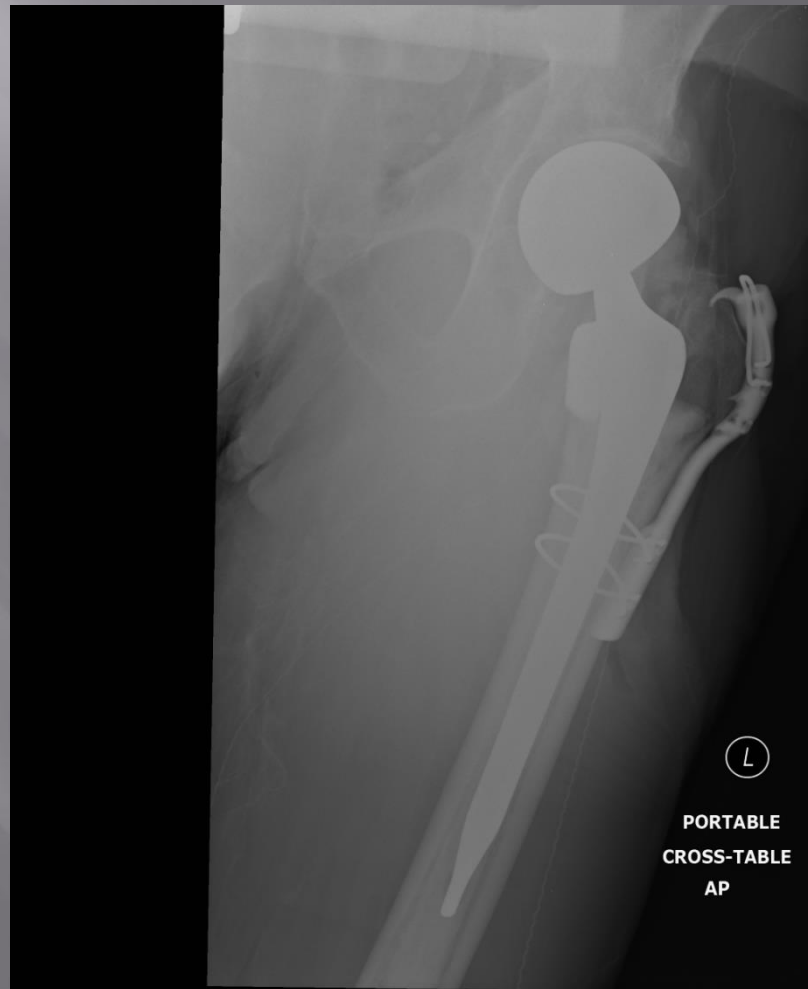

Case 6



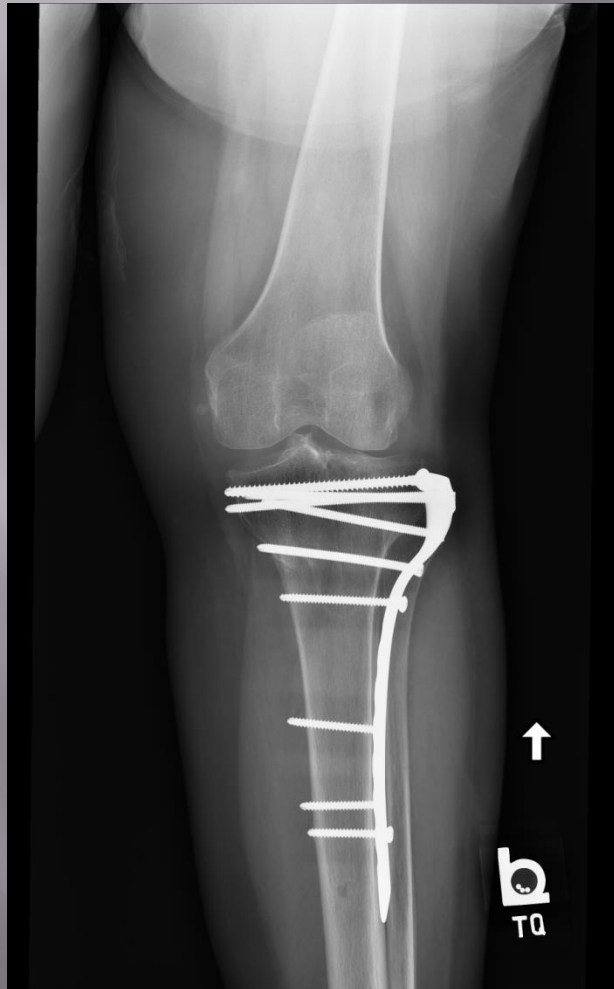

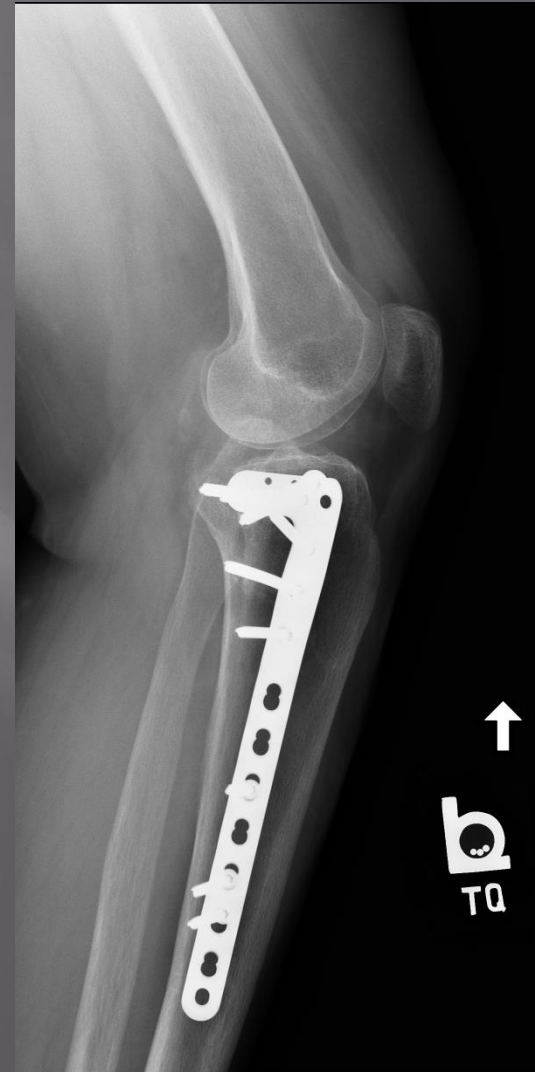

Case 6



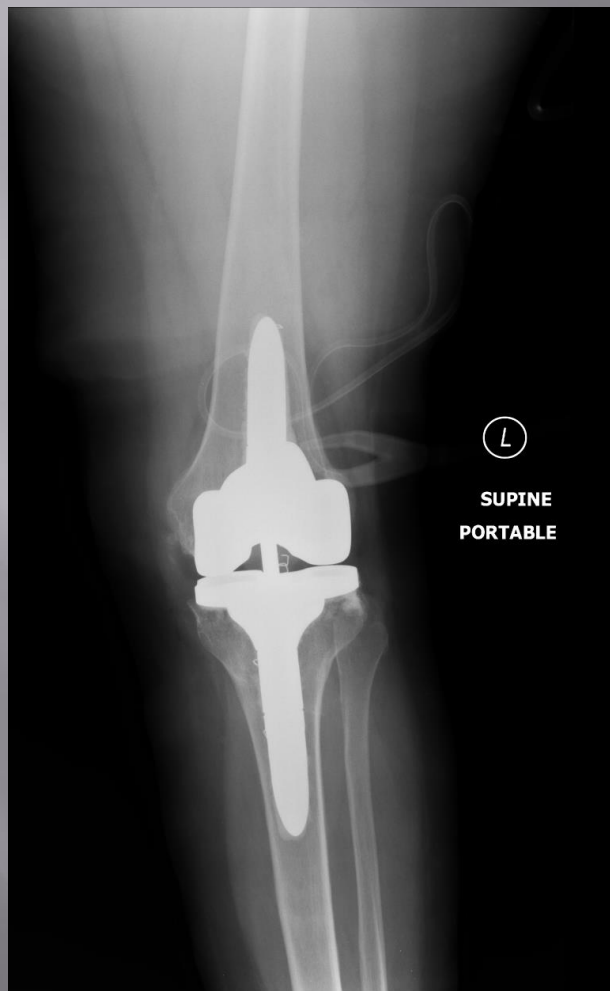

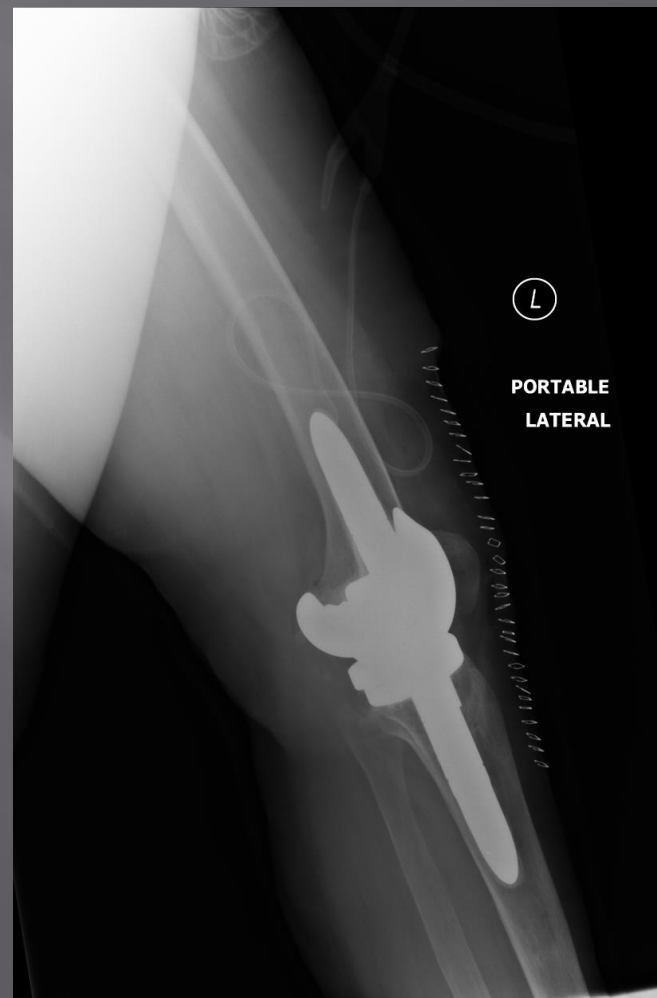

Case 7- knee instability- Rivers





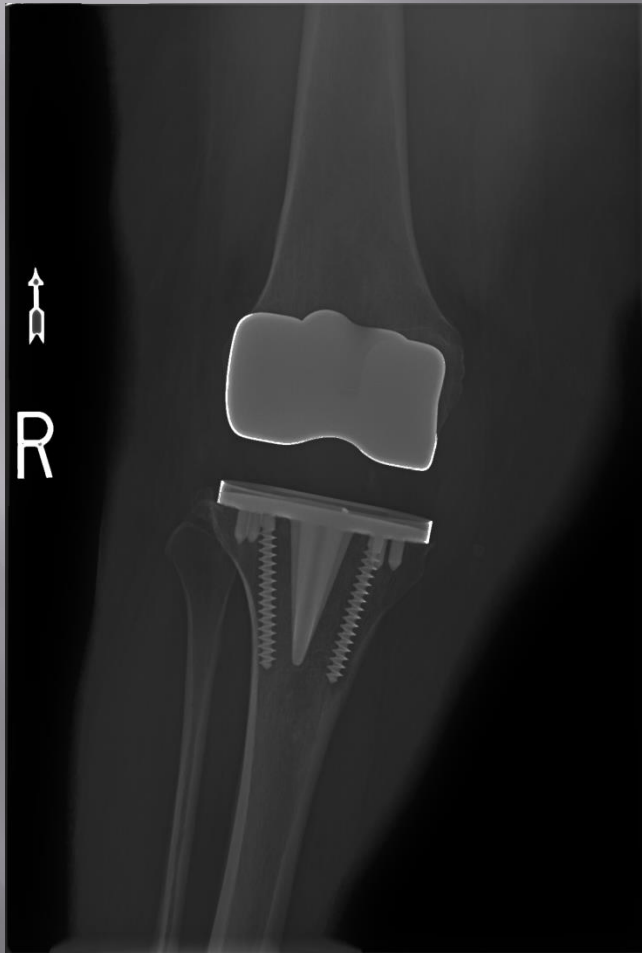

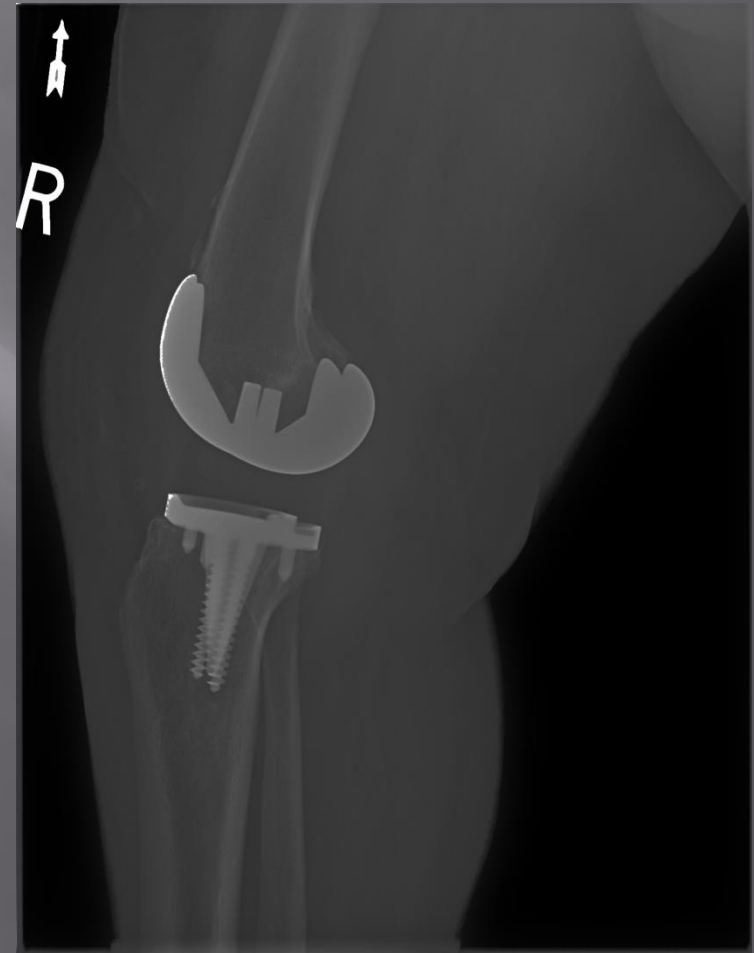

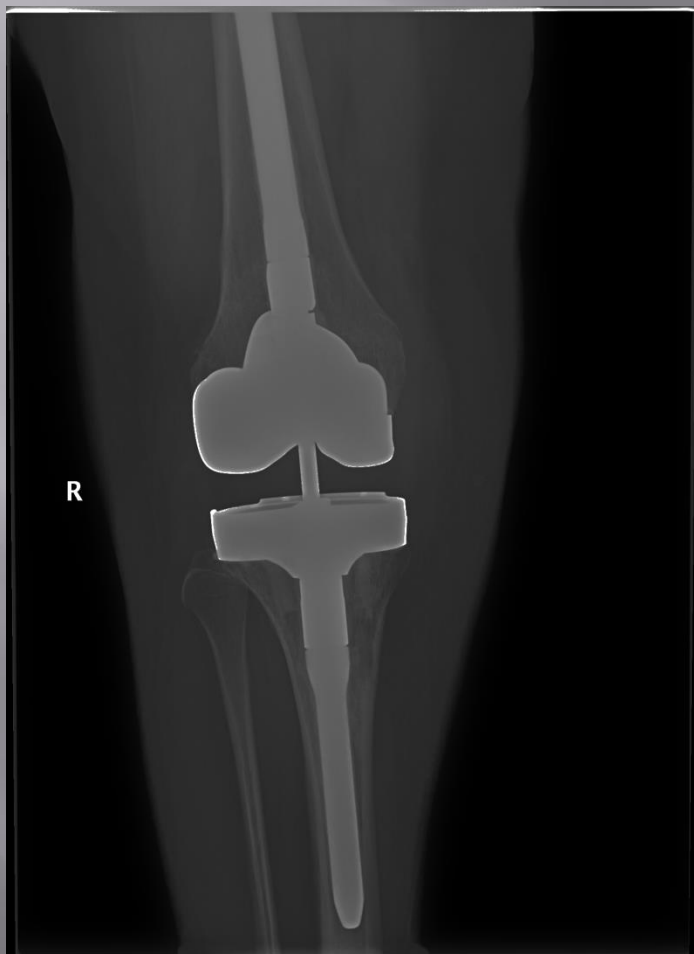

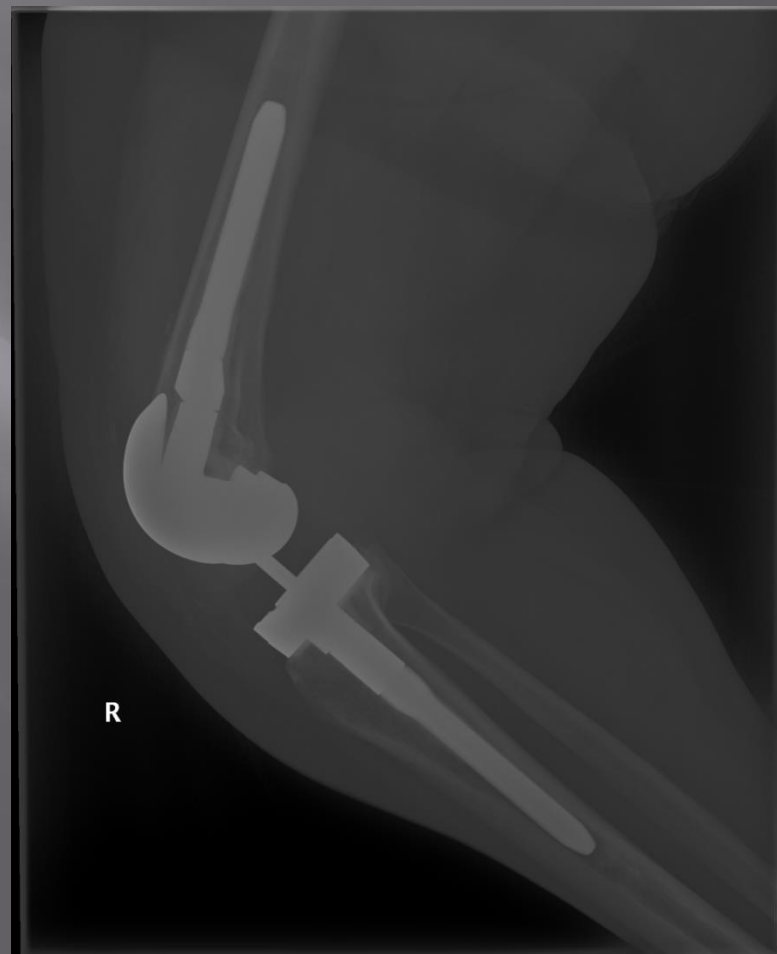

Case 8-Knee instability- Smith



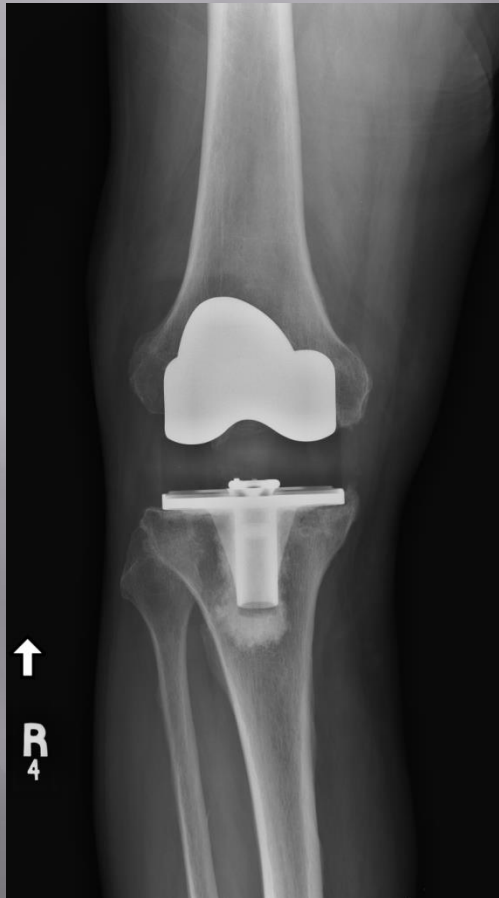

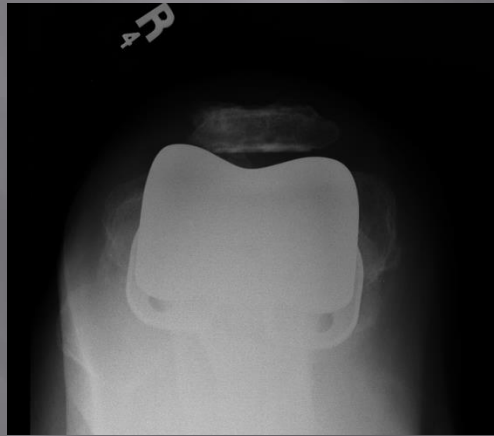

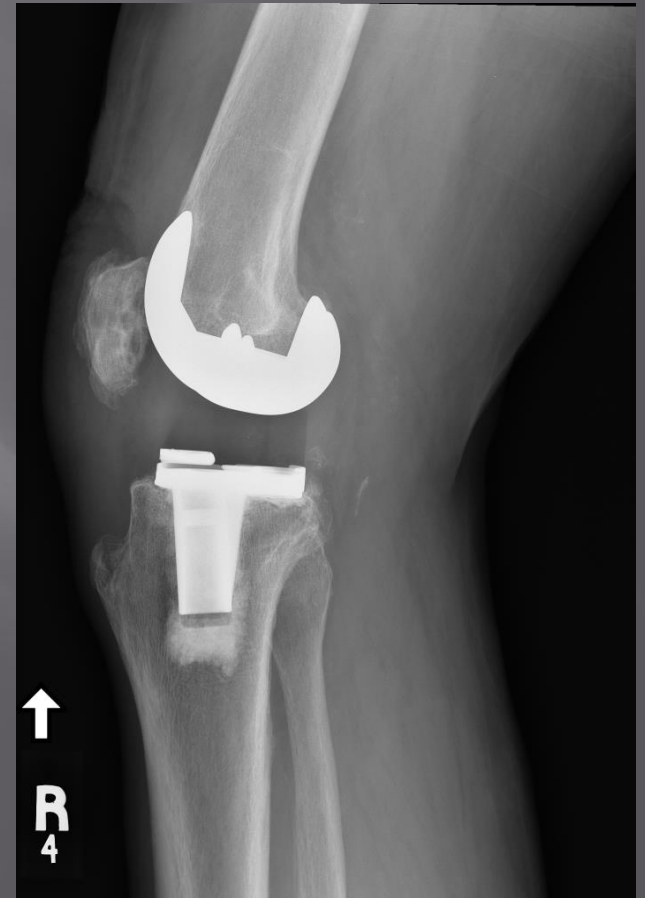

Post-op case 8



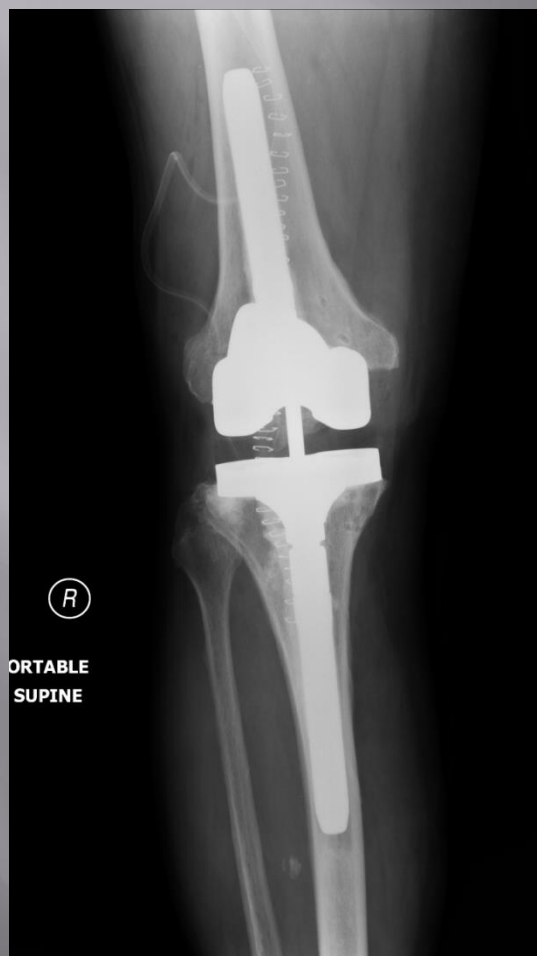

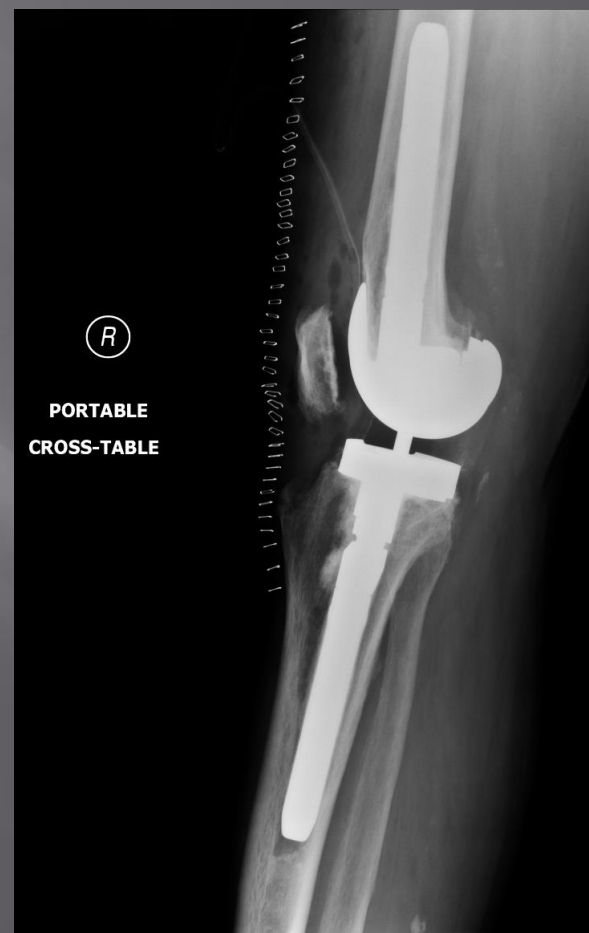

Knee Instability- case 9- Benner

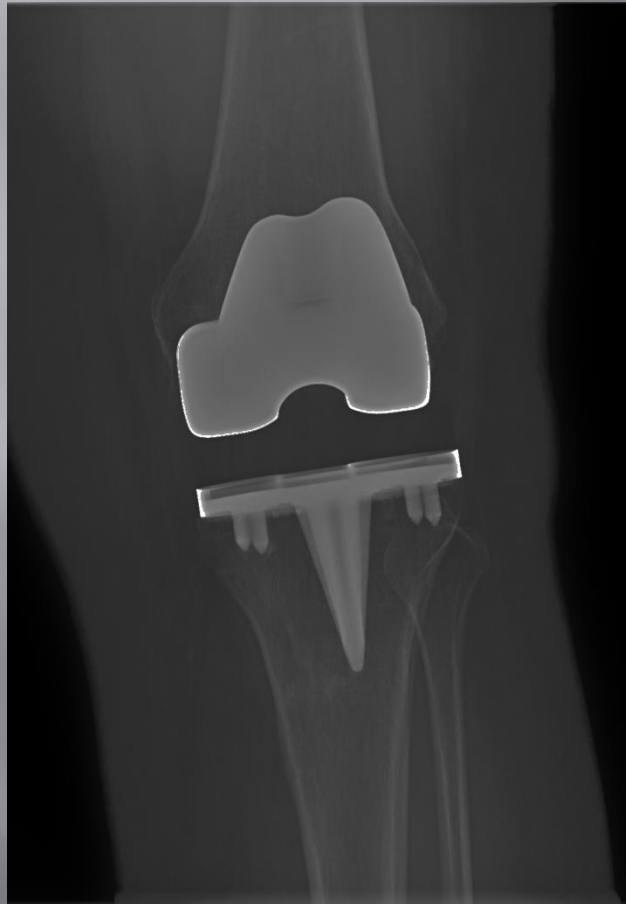

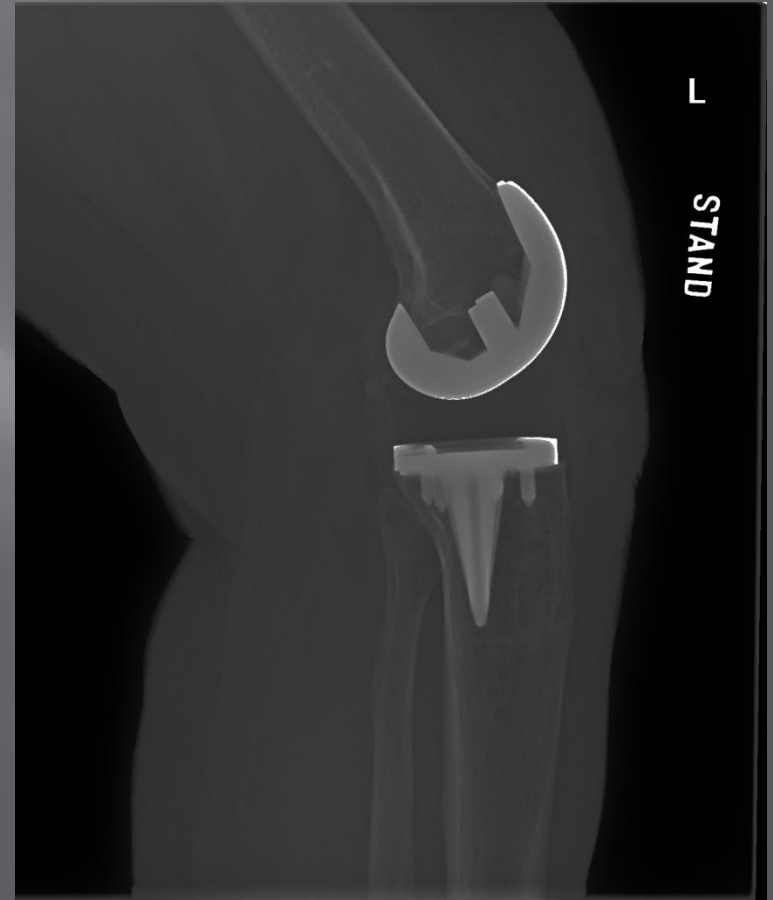

Case 9- post-op

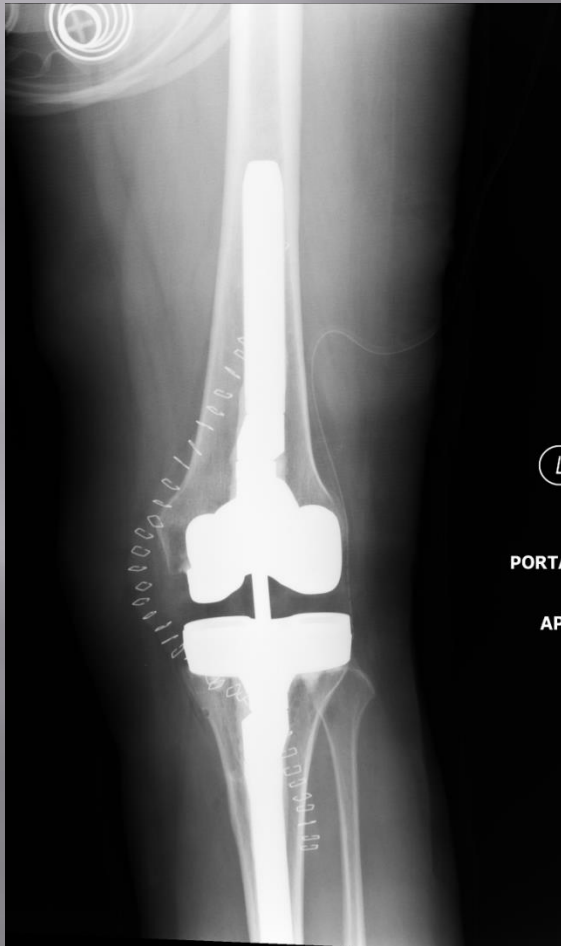

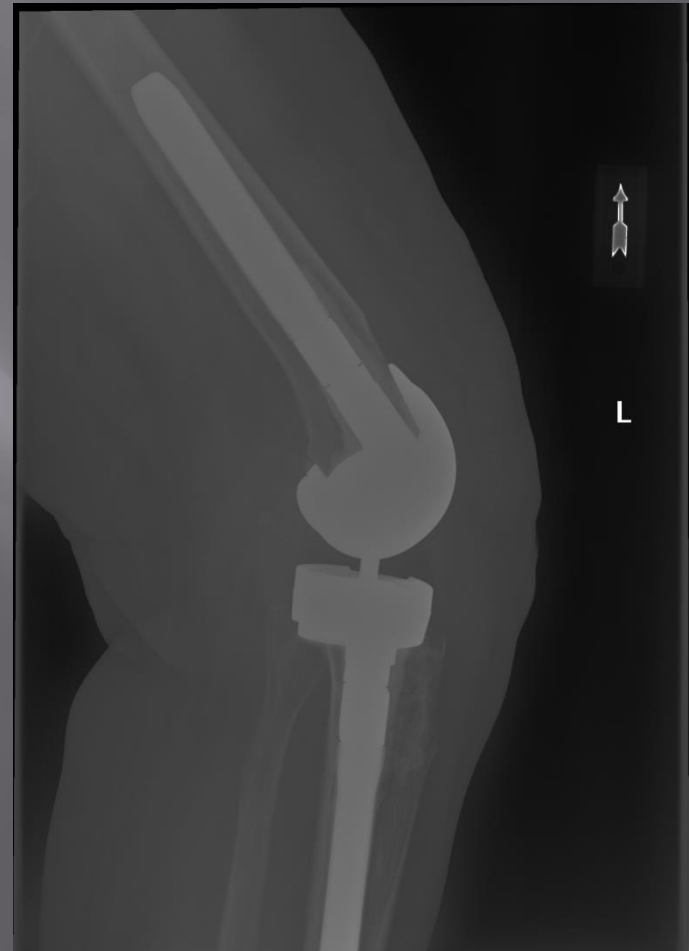

Case-10 knee instability - oconnor

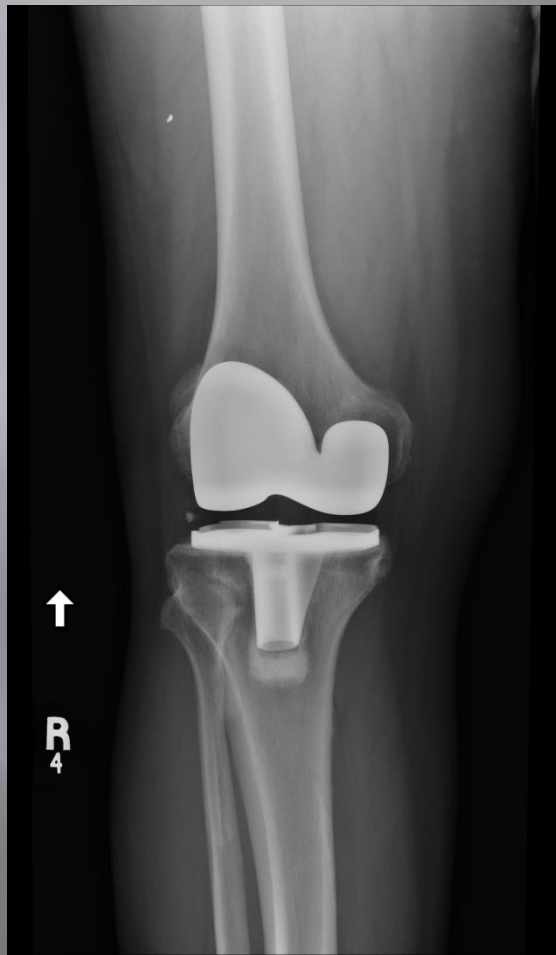

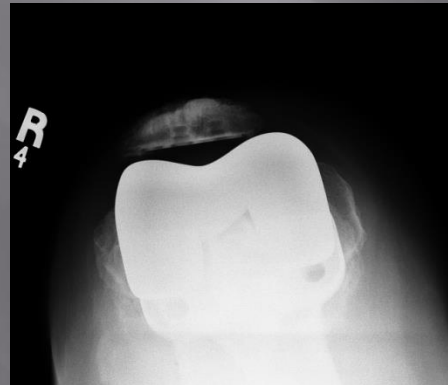

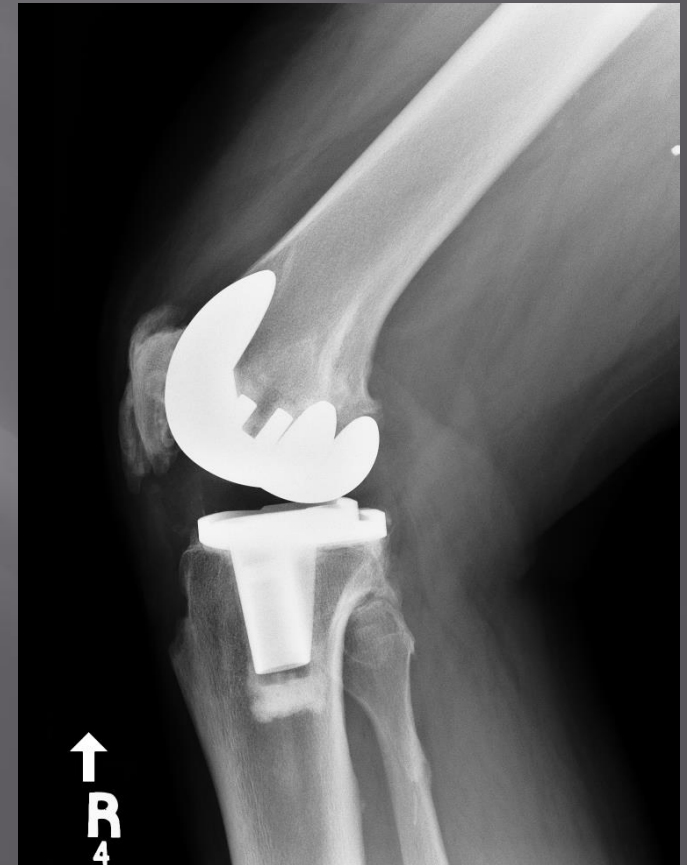

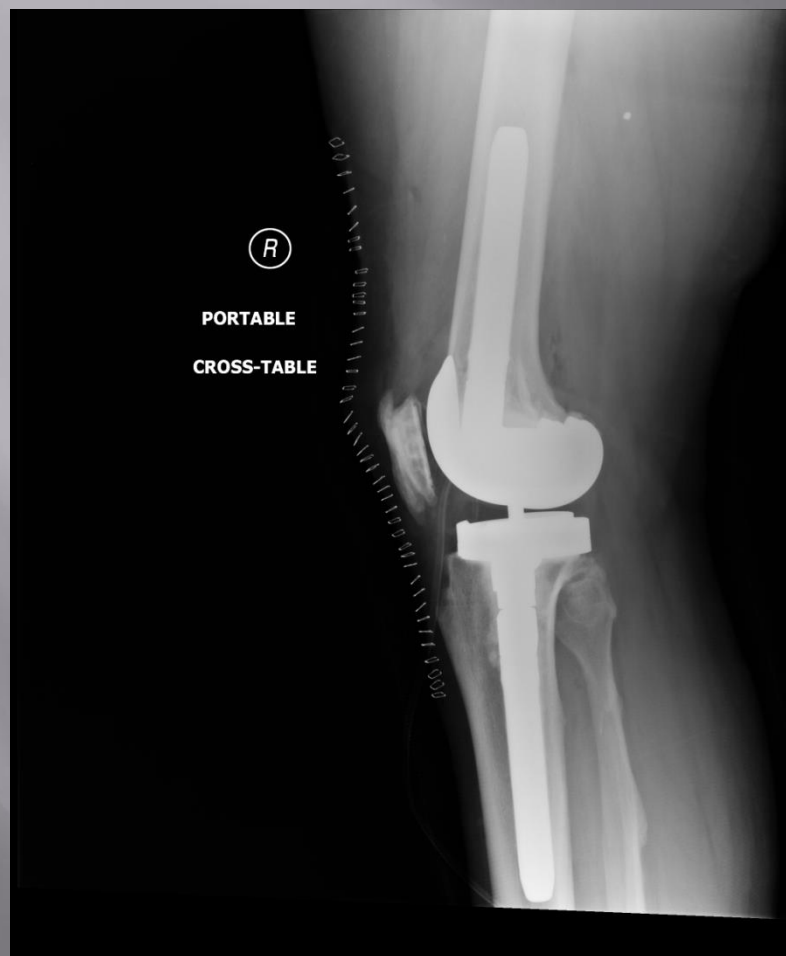

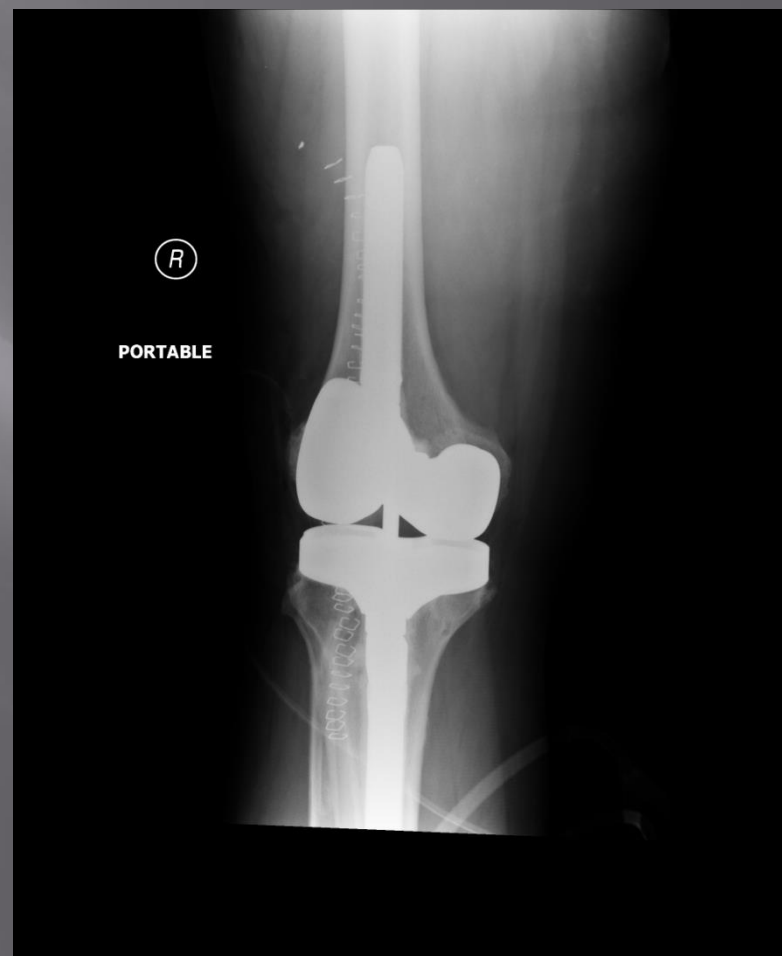

Case 12- knee instability



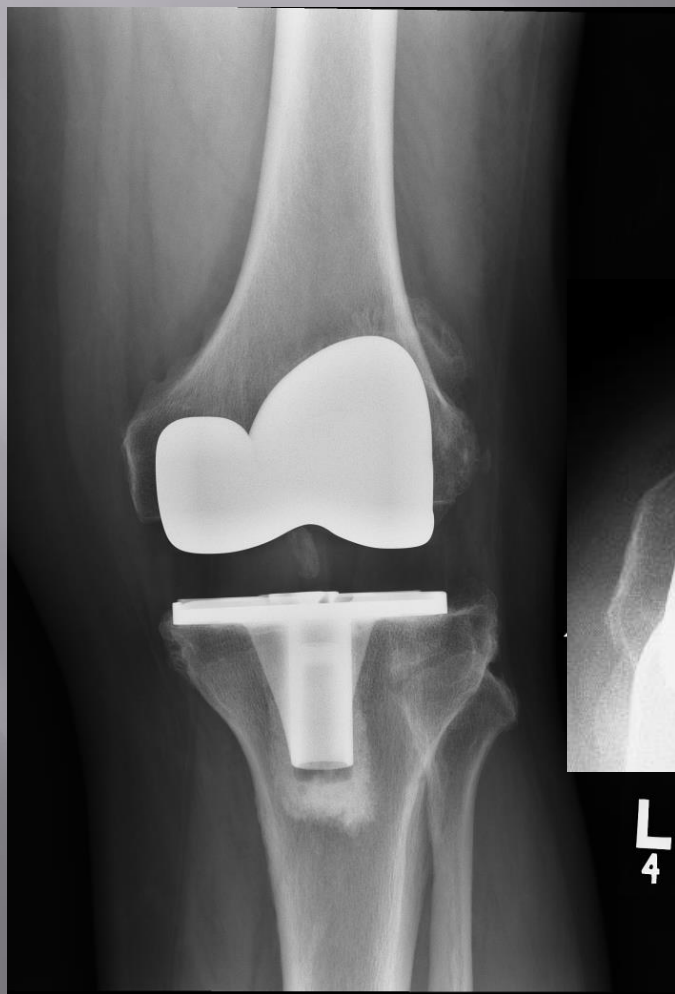

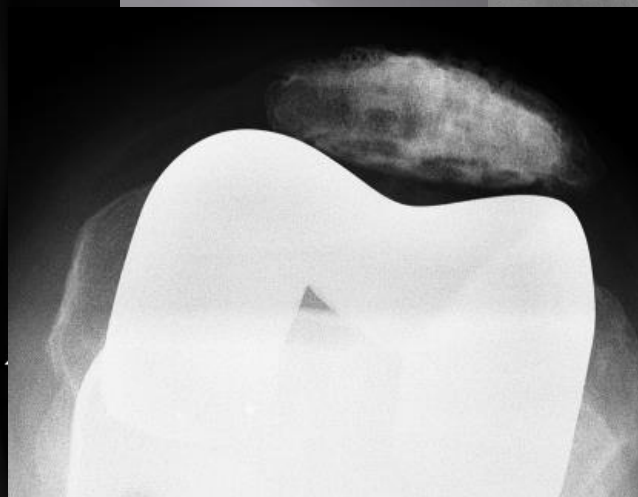

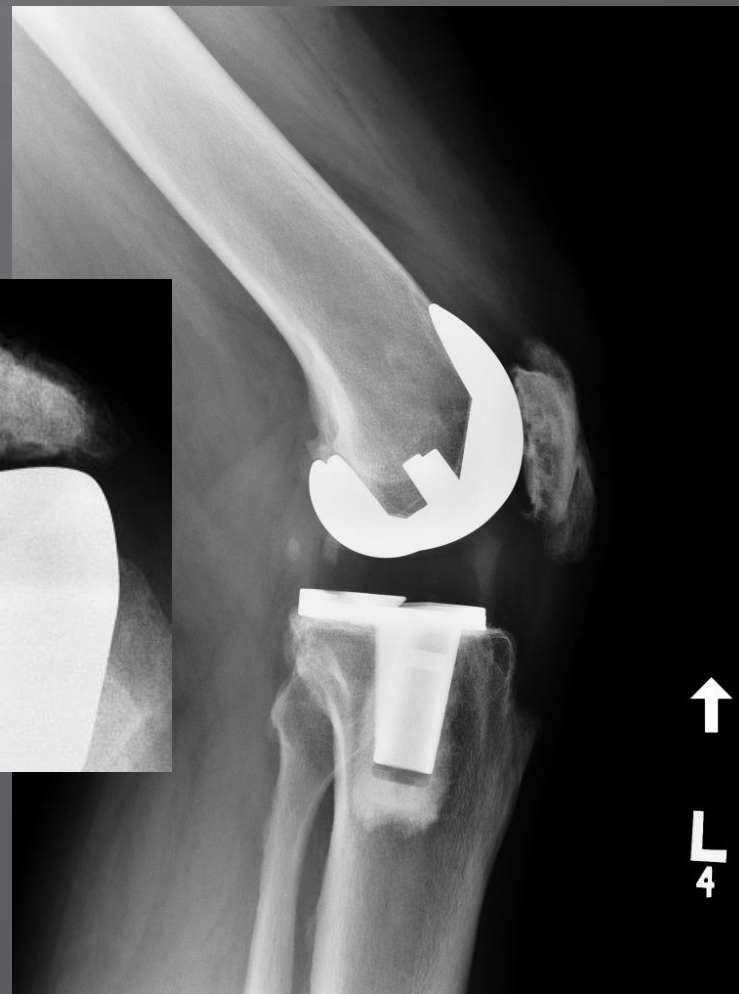

Post-op case 10



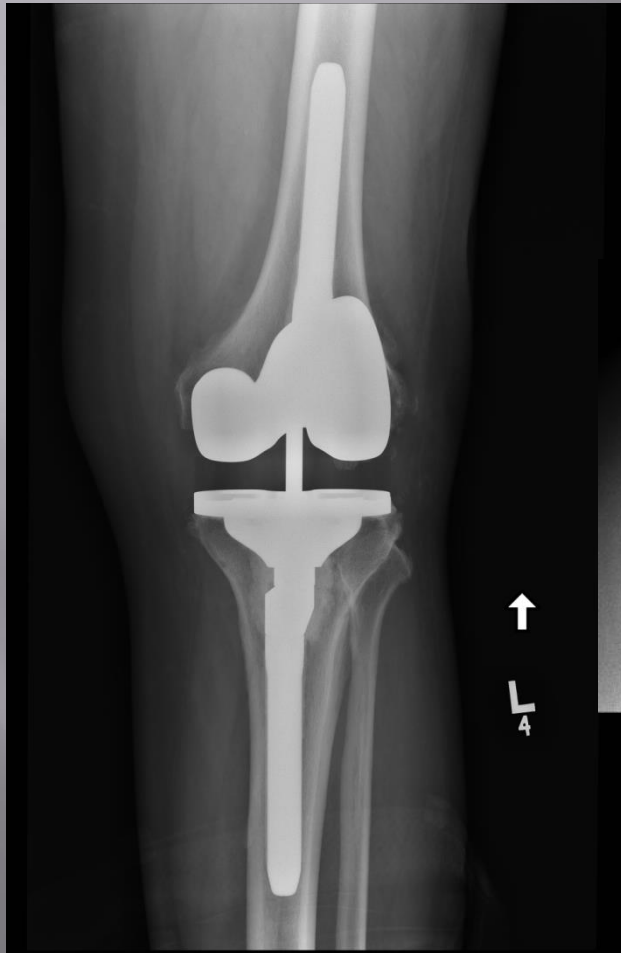

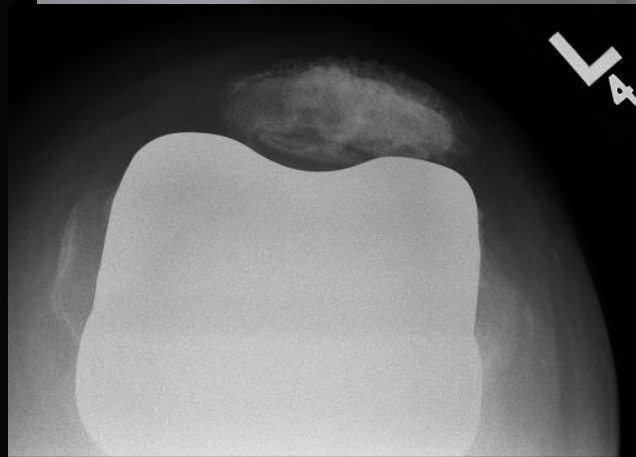

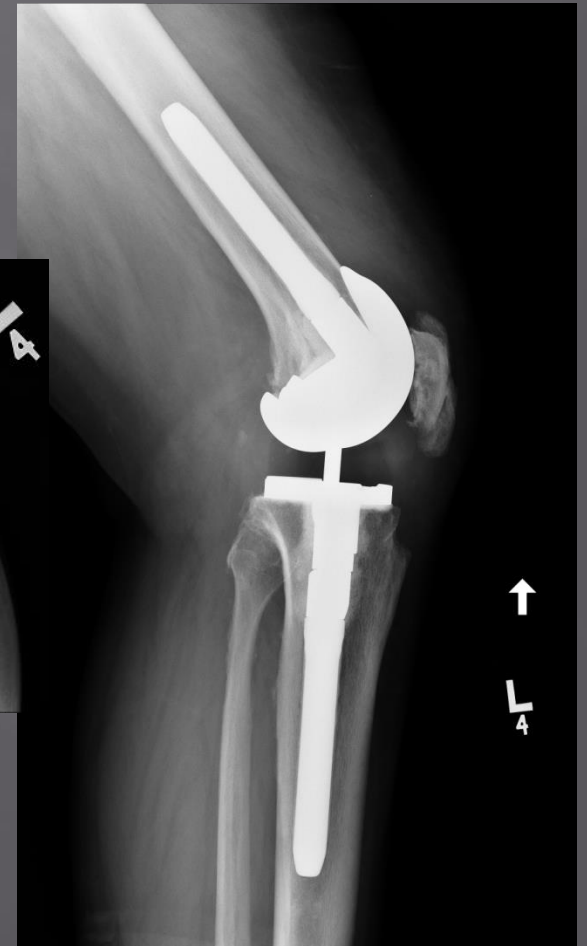

Knee instability- case 11- Williams



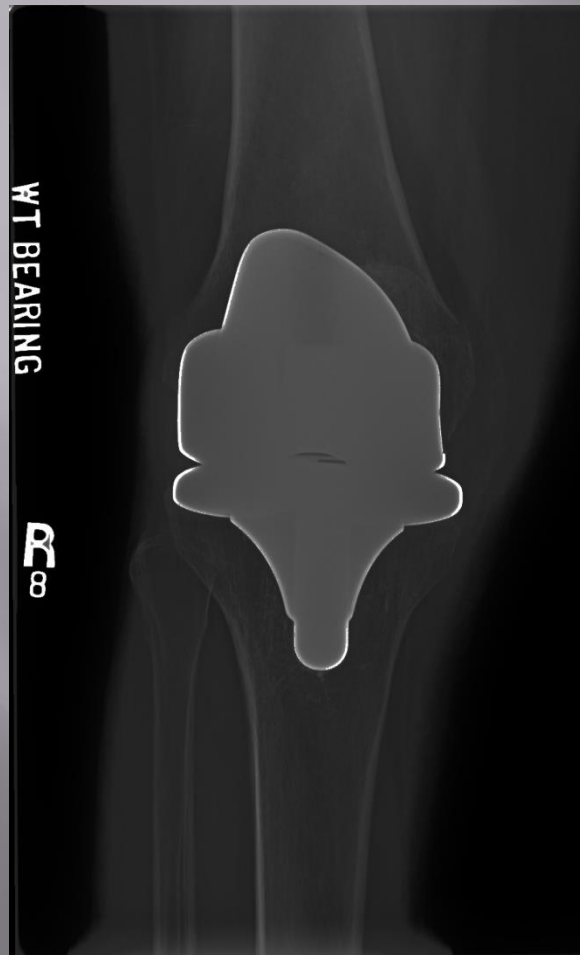

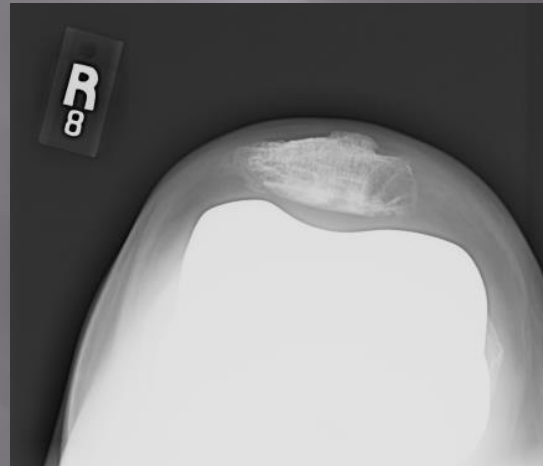

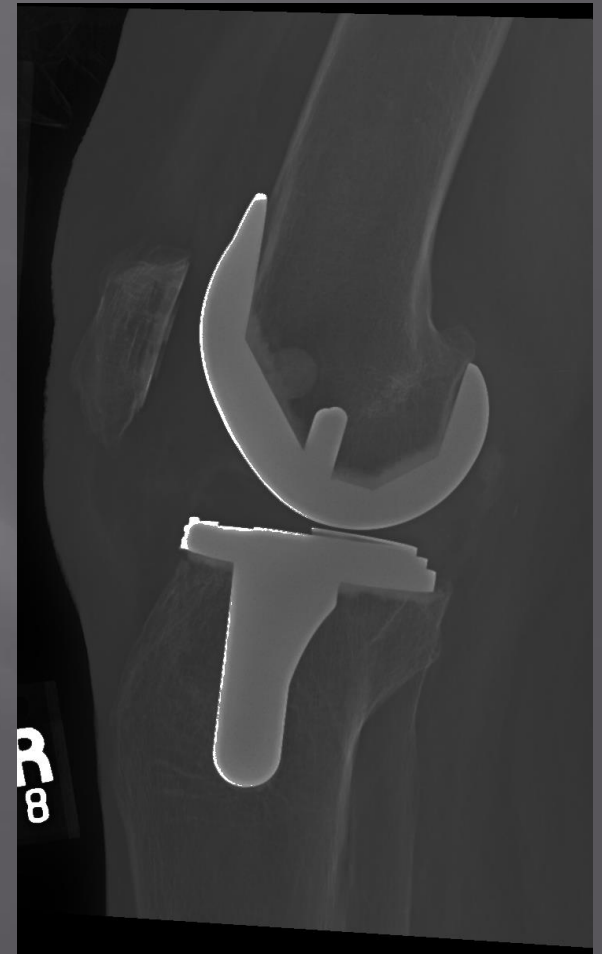

case11



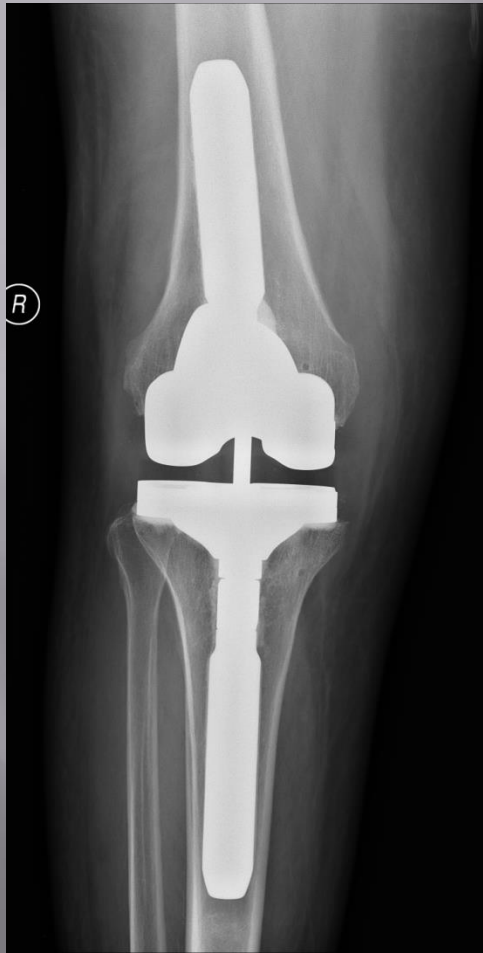

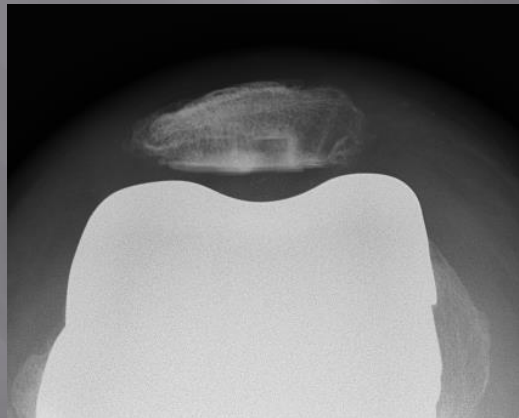

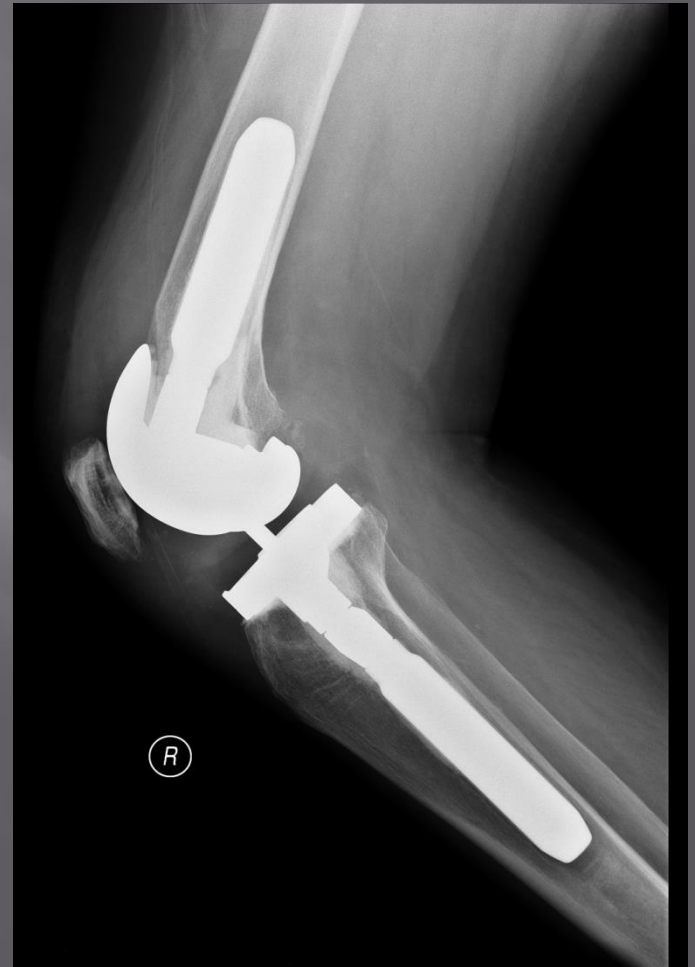

Infected bipolar- ETO





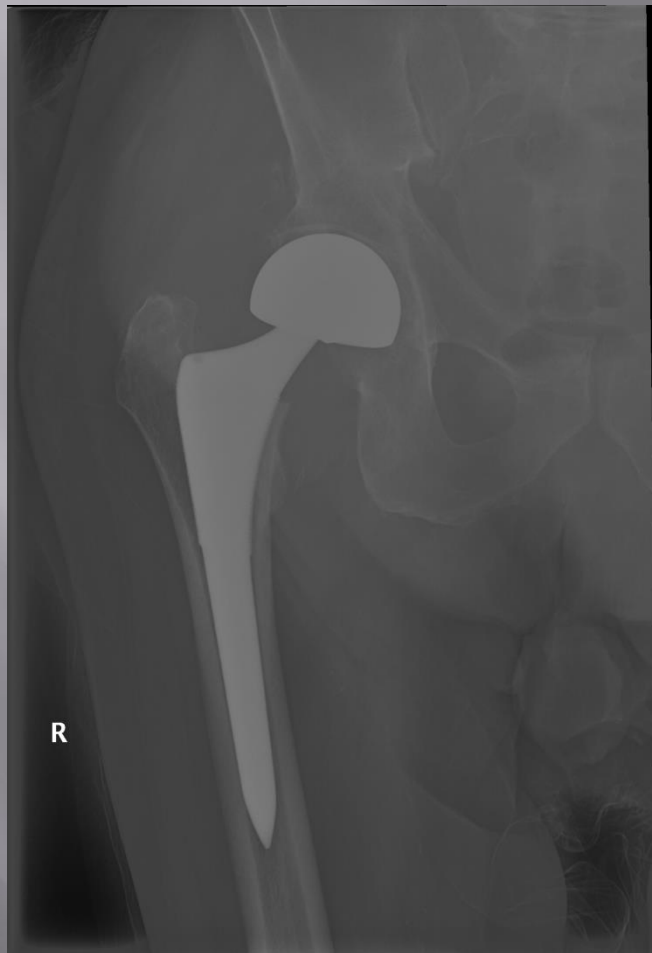

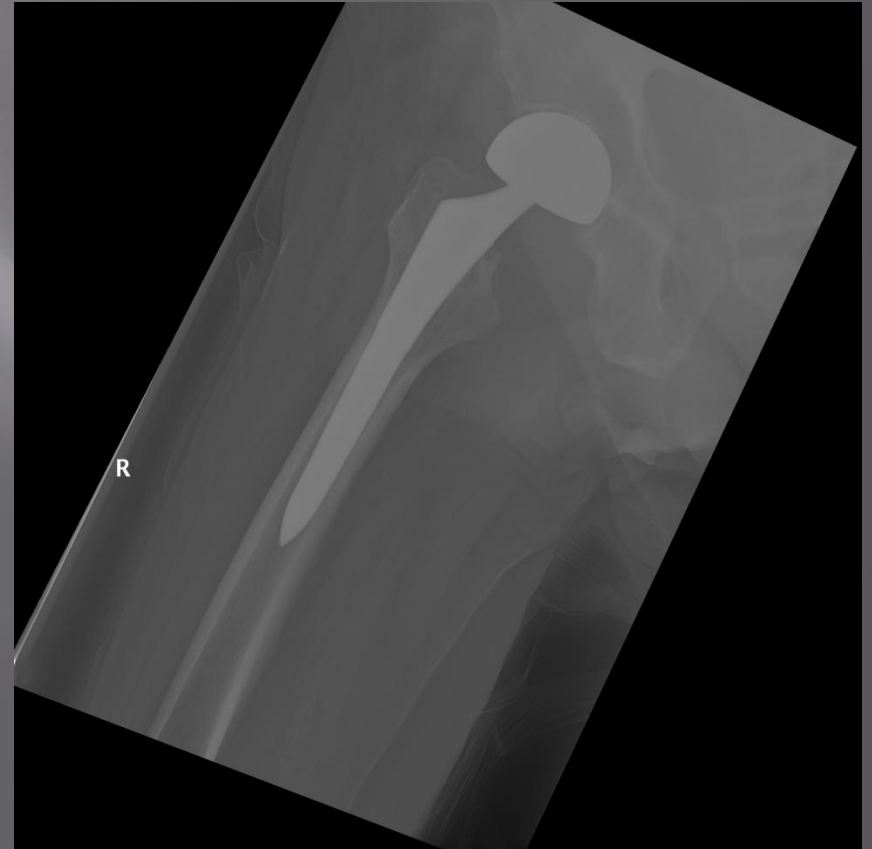

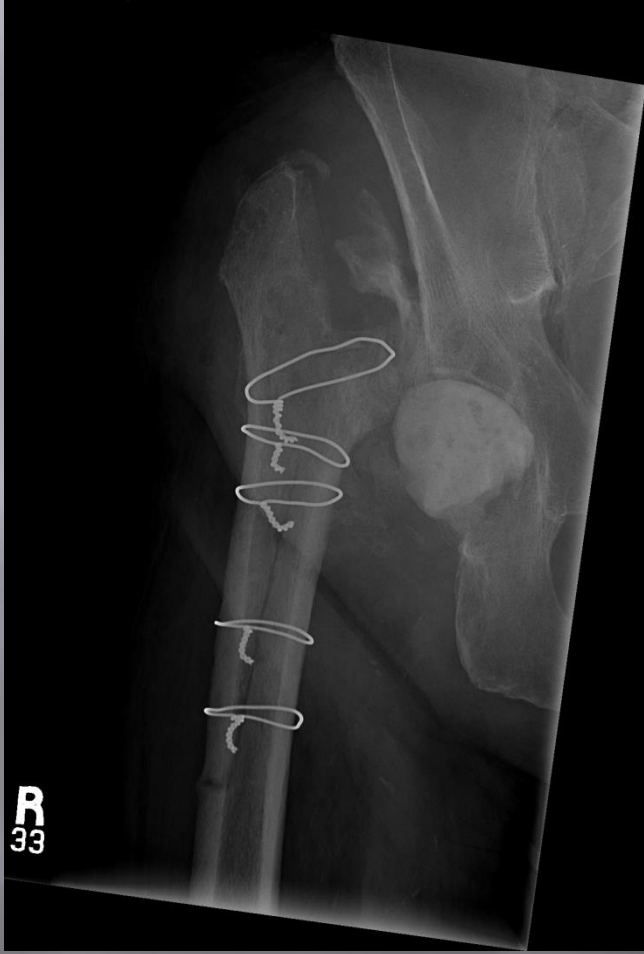

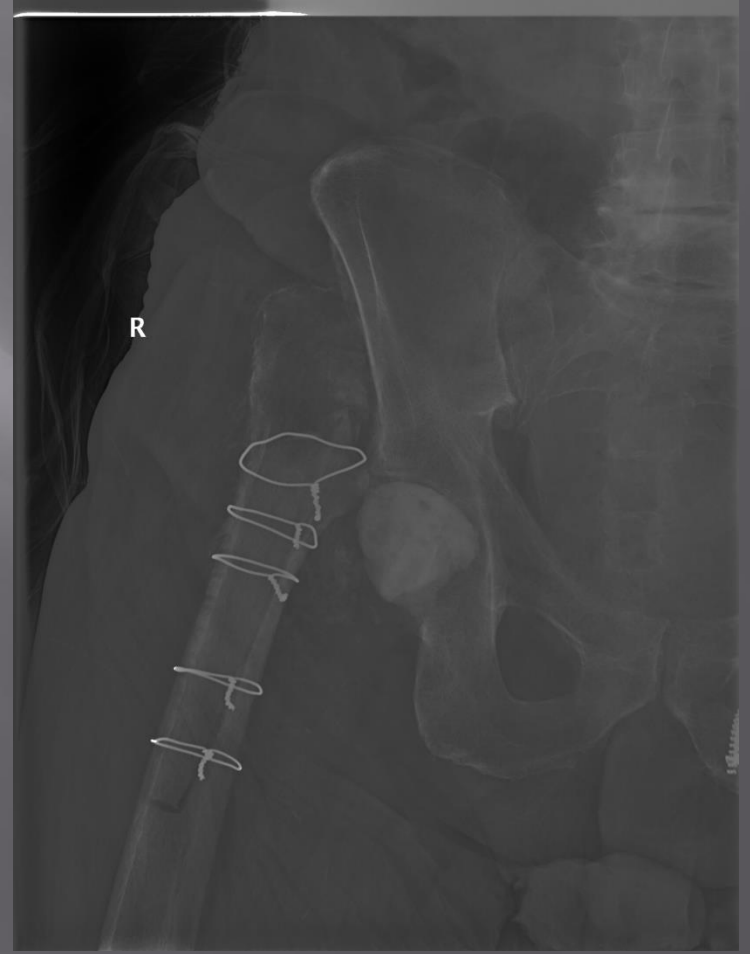

COMPLEX PRIMARY-CASE 13

jones



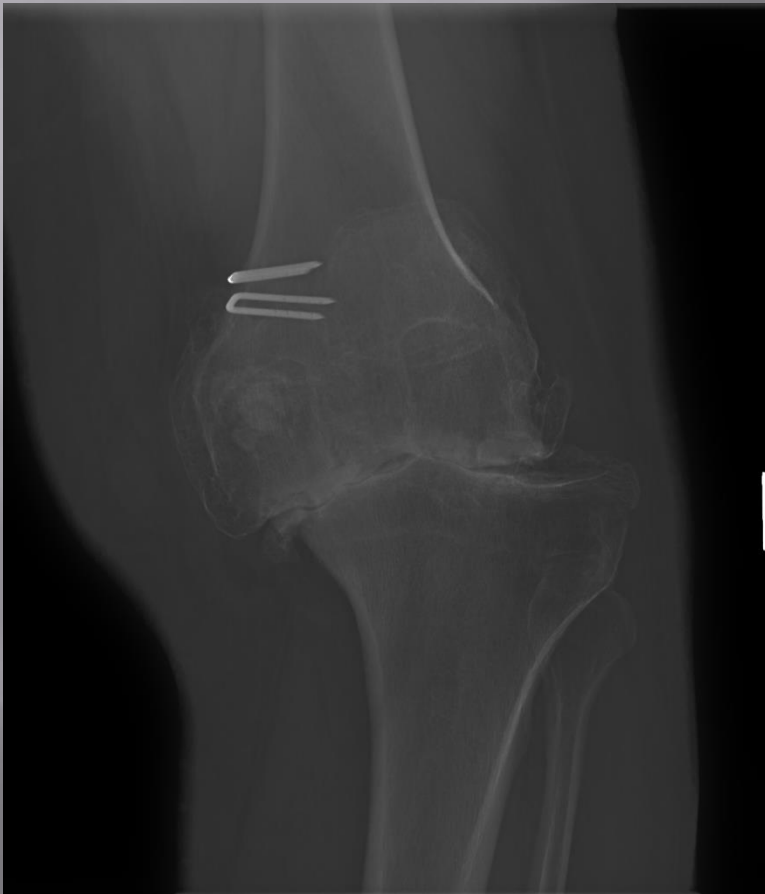

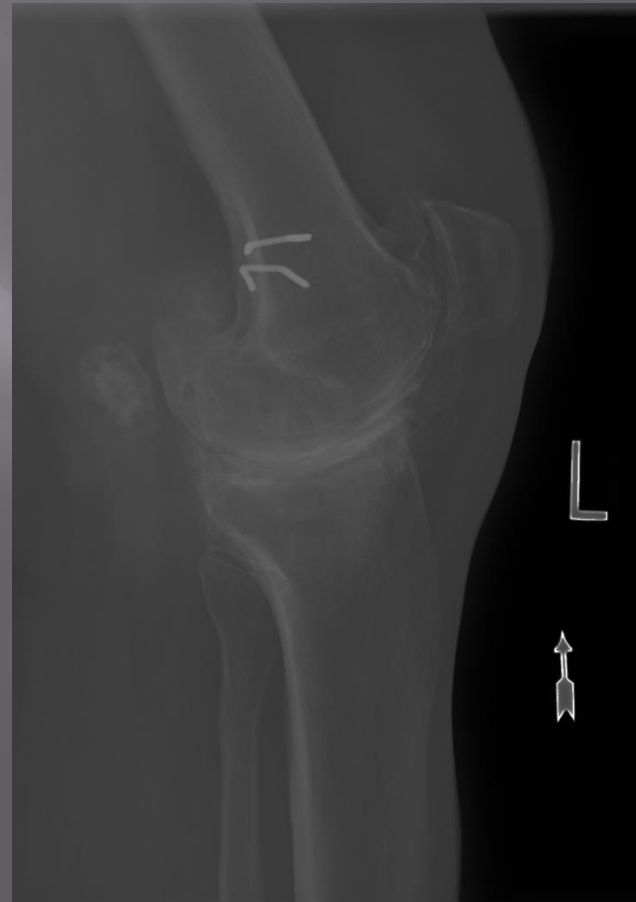

Hinged knee

